# Neurotrauma Reports

Mary Ann Liebert, Inc. 🖉 publisbers

Open camera or QR reader and scan code to access this article and other resources online.



## **ORIGINAL ARTICLE**

### **Open Access**

# Traumatic Encephalopathy Syndrome and Tauopathy in a 19-Year-Old With Child Abuse

Mike Rueb,<sup>1–4,\*</sup> Katrin Rauen,<sup>5,6</sup> Inga Katharina Koerte,<sup>7–9</sup> Alexandra Gersing,<sup>10</sup> Henrik Zetterberg,<sup>11–16</sup> Joel Simrén,<sup>11,12</sup> TES Study Group,<sup>\*\*\*</sup> Matthias Brendel,<sup>17–19,\*\*</sup> and Kristina Adorjan<sup>1,4,20,\*\*</sup>

#### Abstract

The majority of traumatic encephalopathy syndrome (TES) cases have been reported in former contact sport athletes. This is the first case with TES in a 19-year-old male patient with progressive cognitive decline after daily domestic physical violence through repeated hits to the head for 15 years. The patient presented with a moderate depressive episode and progressive cognitive decline. Tau positron emission tomography (PET) with 220 MBq of [<sup>18</sup>F]PI-2620 revealed increased focal signal at the frontal and parietal white/gray matter border. Brain magnetic resonance imaging (MRI) showed a cavum septum pellucidum, reduced left-sided hippocampal volume, and a left midbrain lesion. Cerebrospinal fluid results showed elevated total and p-tau. Neurocognitive testing at admission showed memory deficits clearly below average, and hampered dysfunctions according to the slow processing speed with a low mistake rate, indicating the acquired, thus secondary, attentional deficits. We diagnosed the patient with a TES suggestive of chronic traumatic encephalopathy and classified him as having subtle/mild functional limitation with a most likely transition to mild dementia within the TES criteria.

<sup>5</sup>Department of Geriatric Psychiatry, Psychiatric Hospital Zurich, University of Zurich, Zurich, Switzerland.

- <sup>18</sup>German Center for Neurodegenerative Diseases (DZNE) Munich, Germany.
- <sup>19</sup>Munich Cluster for Systems Neurology (SyNergy), Munich, Germany.
- \*\*Kristina Adorjan and Matthias Brendel contributed equally to this article.
- \*\*\*Further information on the TES Study Group can be found at the end of this article.

<sup>&</sup>lt;sup>1</sup>Department of Psychiatry and Psychotherapy, <sup>8</sup>Department of Child and Adolescent Psychiatry, Psychosomatic, and Psychotherapy, <sup>20</sup>Institute of Psychiatric Phenomics and Genomics, LMU University Hospital, Munich, Germany.

<sup>&</sup>lt;sup>2</sup>Pettenkofer School of Public Health, Munich, Germany.

<sup>&</sup>lt;sup>3</sup>Institute for Medical Information Processing, Biometry and Epidemiology, <sup>4</sup>Center for International Health (CIH LMU), <sup>6</sup>Institute for Stroke and Dementia Research (ISD), <sup>10</sup>Department of Neuroradiology, <sup>17</sup>Department of Nuclear Medicine, LMU University Hospital, LMU Munich, Munich, Germany.

<sup>&</sup>lt;sup>7</sup>Psychiatric Neuroimaging Laboratory, Brigham and Women's Hospital, <sup>9</sup>Department of Psychiatry, Massachusetts General Hospital, Harvard Medical School, Boston, Massachusetts, USA.

<sup>&</sup>lt;sup>11</sup>Department of Psychiatry and Neurochemistry, Institute of Neuroscience and Physiology, the Sahlgrenska Academy at the University of Gothenburg, Mölndal, Sweden. <sup>12</sup>Clinical Neurochemistry Laboratory, Sahlgrenska University Hospital, Mölndal, Sweden.

<sup>&</sup>lt;sup>13</sup>Department of Neurodegenerative Disease, Institute of Neurology, <sup>14</sup>UK Dementia Research Institute, University College London, London, United Kingdom.

<sup>&</sup>lt;sup>15</sup>Hong Kong Center for Neurodegenerative Diseases, Hong Kong, China.

<sup>&</sup>lt;sup>16</sup>Wisconsin Alzheimer's Disease Research Center, University of Wisconsin School of Medicine and Public Health, University of Wisconsin-Madison, Madison, Wisconsin, USA.

<sup>\*</sup>Address correspondence to: Mike Rueb, MD, Department of Psychiatry and Psychotherapy, LMU University Hospital, Nussbaumstraße 7, 80336 Munich, Germany; E-mail: mike.rueb@med.uni-muenchen.de

<sup>©</sup> Mike Rueb *et al.*, 2023; Published by Mary Ann Liebert, Inc. This Open Access article is distributed under the terms of the Creative Commons License [CC-BY] (http://creativecommons.org/licenses/by/4.0), which permits unrestricted use, distribution, and reproduction in any medium, provided the original work is properly cited.

This report underlines child abuse as a relevant criterion in diagnosing TES in cases with repetitive hits to the head. In addition to clinical markers, we show the relevance of fluid tau biomarkers and tau-PET to support the diagnosis of TES according to the recently published diagnosis criteria for TES.

**Keywords:** cognitive decline; physical child abuse; PI-2620; tau PET; tau protein; traumatic encephalopathy syndrome

#### Introduction

A causal correlation between child maltreatment and mental disorders is well known.<sup>1</sup> The long-term effects of repeated hits to the head gain increased attention because of the mounting evidence of tauopathies and neurodegenerative disorders associated with exposure to repeated hits to the head.<sup>2</sup> Recently, a consensus statement on the diagnostic criteria of traumatic encephalopathy syndrome (TES) was published.<sup>3</sup> Most reported cases of TES have been found in former contact sport athletes or military veterans.<sup>2</sup> Chronic traumatic encephalopathy (CTE) has previously been found post-mortem in victims of physical abuse.<sup>4</sup>

Here, we report the first case with TES suggestive of CTE in a 19-year-old male patient after daily domestic physical violence through repeated hits to the head for 15 years until age 16. The patient presented with a depressive syndrome, progressive failure in professional and daily activities over the past 12 months, as well as subjective, progressive cognitive dysfunction since approximately 3 years. At admission, there were severe attentional, concentration (onset at age 7), and memory deficits (onset at age 12), depressed mood, reduced activity, rumination, feelings of worthlessness, negative prospects, and insomnia for 3 years. The patient reported being neglected, emotionally (blaming, ridiculing, rejecting, threatening, and frightening) and physically (repeated hits to the head with her hand, fist, and sometimes with objects such as a wooden washing spoon) abused daily by his mother for 15 years based on self-report as well as next-to-kin reports provided by his father (Supplementary Table S3).

#### **Methods and Results**

We performed a tau-PET (positron emission tomography) with 220 MBq of [<sup>18</sup>F]PI-2620 that showed an increased focal PI-2620 binding at the frontal and parietal white/gray matter border (see Fig. 1). Isolated cortical areas were observed with moderate focally increased binding (e.g., frontal gyrus superior left). Significantly increased binding was observed in the skull, most likely reflecting bone marrow activation. Brain magnetic resonance imaging (MRI) showed a cavum septum pellucidum, reduced left-sided hippocampal volume, and a left midbrain lesion (Fig. 2). Cerebrospinal fluid (CSF) results showed elevated total and p-tau (Supplementary Table S2). Neurocognitive testing at admission showed memory deficits clearly below average, and hampered dysfunctions according to the slow processing speed with a low mistake rate, indicating the acquired, thus secondary, attentional deficits (Supplementary Table S1). Additional clinical details are provided in the Supplementary Appendix.

#### Discussion

This case highlights TES as a relevant differential diagnosis in such clinical cases with unclear attention deficit disorder or depression with loss of independence in daily activities and progressive cognitive burdens in the context of child abuse.

It remains to be shown that next-generation tau-PET tracers overcome the limited agreement of [<sup>18</sup>F]flortaucipir binding with post-mortem neuropathological findings in CTE. Importantly, some next-generation tau-PET tracers show a strong affinity to 4-repeat tau, which is predominantly present in mild disease.<sup>5</sup> Thus, [<sup>18</sup>F]PI-2620<sup>6</sup> may have more potential to detect tau deposition in mild CTE cases compared to [<sup>18</sup>F]RO-948 and [<sup>18</sup>F]MK-6240, which did not indicate relevant binding in 4-repeat tauopathies *in vivo* or *in vitro*.

With brain MRI, presence of a cavum septum pellucidum was revealed, which has previously been reported in persons at high risk for CTE.<sup>7</sup> The reported patient demonstrated a significantly reduced volume of both hippocampi in comparison to an age-matched cohort, in synopsis to the otherwise normal parenchymal volume in the other brain regions. This may indicate a subtle, beginning atrophy of the medial temporal lobes, which again is a potential early *in vivo* imaging marker to identify patients at high risk for CTE.<sup>8</sup>

Given that there are no established biomarkers for CTE, the lumbar puncture is not necessary for the diagnosis of TES as per the consensus guideline.

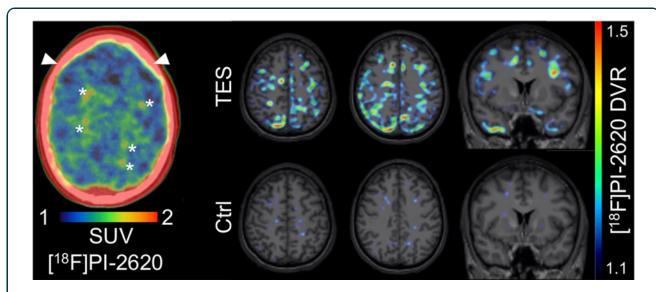

**FIG. 1.** Tau-PET. Left, static tau-PET/CT image (20–40 min p.i.) as assessed in clinical routine, indicating focal lesions of increased tracer uptake at the frontal and parietal white/gray matter border (\*) and elevated skull uptake (white arrows). Right, parametric semiquantitative tau-PET images derived from the full 60-min scan (DVR), upon an MRI template (masked extracerebral structures). Upper row shows the patient, lower row shows a tau-negative control (47 years, male). Semiquantitative comparison confirmed elevated focal tau-PET signal predominantly observed at the white/gray matter border in the patient. A dynamic 60-min PET emission was recorded upon bolus (10-sec) tracer injection using a Siemens Biograph 64 PET/CT scanner (Siemens Healthineers, Erlangen, Germany). A low-dose CT served for attenuation correction. Imaging data were reconstructed using an iterative OSEM3D algorithm and binned into 35 frames (12×5,  $6\times10s$ ,  $3\times20s$ ,  $7\times60s$ ,  $4\times300s$ ,  $3\times600s$ ). Multi-linear reference tissue modeling 2 was performed using the cerebellum (excluding the dentate nucleus and superior layers) as a reference tissue. For simplified quantification, the 20- to 40-min SUV was calculated. Parametric data of the patient were visually compared to a cognitively unimpaired 47-year-old male after projection upon an MRI template. CT, computed tomography; DVR, distribution volume ratio; MRI, magnetic resonance imaging; PET, positron emission tomography; SUV, standard uptake value.

**FIG. 2.** Brain MRI. Brain MRI showing a left midbrain lesion: an axial 2-mm reformation of the 3D T2 sequence (**A**) with a faint crescenteric focus of T2 signal hyperintensity (red oblique arrow). This correlates with the T1 signal hypointensity (red oblique arrow) of the 3D T1 GRE sequence (**B**). Further, an axial 2-mm reformation of the 3D T2 sequence (**C**) revealed the presence of a cavum septum pellucidum (total length, 14 mm; vertical red arrow). The coronal 2-mm reformation of the 3D T2 sequence (**D**) shows subtle widening of the temporal horns of the lateral ventricles bilaterally and a slight reduction in volume of the hippocampi (red oblique arrows). Brain MRI was performed using the following sequences: 3D T1 gradient echo (GRE); 3D diffusion tensor imaging (DTI); 3D T2 turbo spin echo (TSE); 3D fluid-attenuated inversion recovery (FLAIR); coronal T2-weighted (2-mm slice thickness); axial T2\*; and SWI. Images were assessed using a structured report based on the NINDS Common Data Elements (CDEs) for traumatic brain injury. Automated volumetric segmentation was performed using the 3D T1 GRE sequence and the software-tool md.brain v1.1.1, which compares individual values to a normative database comprised of several thousand persons 18–92 years of age while accounting for age, sex, and intracranial volume. 3D, three-dimensional; MRI, magnetic resonance imaging; NINDS, National Institute of Neurological Disorders and Stroke; SWI, susceptibility weighted imaging.

However, obtaining values for biomarkers of neurodegeneration (neurofilament light chain; NfL), in both CSF and plasma, allowed us to measure both the presence and have a baseline value to track future development of neuronal injury, given that both the absolute values of CSF and plasma NfL as well as the rate of change in NfL have been found to be increased in neurodegenerative disorders.<sup>9</sup> In addition, the increased CSF tau concentrations suggest central nervous system tau pathophysiology, which is a defining feature of

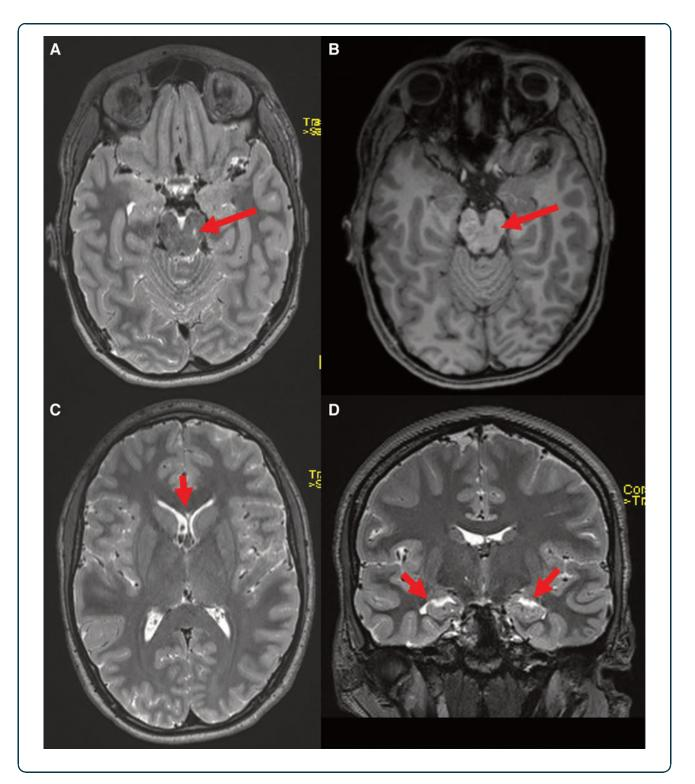

CTE,<sup>10</sup> although the link between tau pathology in CTE and CSF tau biomarkers has not yet been established.<sup>10</sup>

#### Conclusion

Our findings showed the clinical relevance of the additional diagnostics, including modern tau biomarkers and tau-PET, to investigate the suspicion of TES according to the recently published diagnosis criteria for TES, given that we found several surrogates of tau accumulation in the brain even in this adolescent patient. The value of next-generation tau-PET tracers should be evaluated in cases of suspected TES, given that the combination of neuroimaging, fluid biomarkers, and monitoring of neurobehavioral symptoms may strengthen the diagnosis of TES at an early stage. We encourage clinicians to consider TES as a differential diagnosis when diagnosing a patient with unspecific symptoms and a history of exposure to repeated hits to the head. Further, we suggest expanding the current version of the diagnostic criteria of TES<sup>3</sup> to include repeated hits to the head in the context of physical abuse.

#### Acknowledgments

We thank Klaus Seelos, Sylvia de Jonge, and the nurses of the ward where the patient was treated.

#### **Authors' Contributions**

M.R., K.R., M.B., I.K., and K.A. have made a substantial contribution to the concept and design of the manuscript. M.R., K.R., M.B., I.K., A.G., H.Z., J.S., and K.A. have made a substantial contribution to the interpretation of the data. M.R. and K.A. drafted the manuscript, and all authors revised it critically for important intellectual content. All authors approved the version to be published. All authors agreed to be accountable for all aspects of the work in ensuring that questions related to the accuracy or integrity of any part of the work are appropriately investigated and resolved.

#### **TES Study Group**

Jenny Zeumer, Department of Psychiatry and Psychotherapy, LMU University Hospital, Munich, Germany; Nadia Bieler, Department of Psychiatry and Psychotherapy, LMU University Hospital, Munich, Germany; Oemer Faruk Oeztuerk, Department of Psychiatry and Psychotherapy, LMU University Hospital, Munich, Germany, and International Max Planck Research School for Translational Psychiatry, Munich, Germany; Tilman Bondzio, Department of Psychiatry and Psychotherapy, LMU University Hospital, Munich, Germany, and Schoen Clinic Roseneck, Prien am Chiemsee, Germany; Annedore Bodenbender, Department of Psychiatry and Psychotherapy, LMU University Hospital, Munich, Germany; Andreas Behringer, Department of Psychiatry and Psychotherapy, LMU University Hospital, Munich, Germany; Maximilian Scheifele, Department of Nuclear Medicine, LMU University Hospital, Munich, Germany; Gabriela Latour, Department of Geriatric Psychiatry, Psychiatric Hospital Zurich, University of Zurich, Switzerland.

#### **Funding Information**

No funding was received for this work.

#### **Author Disclosure Statement**

M.B. received speaker honoraria from GE healthcare, Roche, and LMI and is an advisor of LMI. H.Z. has served at scientific advisory boards and/or as a consultant for AbbVie, Acumen, Alector, Alzinova, ALZPath, Annexon, Apellis, Artery Therapeutics, AZTherapies, CogRx, Denali, Eisai, Nervgen, Novo Nordisk, Optoceutics, Passage Bio, Pinteon Therapeutics, Prothena, Red Abbey Labs, reMYND, Roche, Samumed, Siemens Healthineers, Triplet Therapeutics, and Wave; has given lectures in symposia sponsored by Cellectricon, Fujirebio, Alzecure, Biogen, and Roche; and is a cofounder of Brain Biomarker Solutions in Gothenburg AB (BBS), which is a part of the GU Ventures Incubator Program (outside the submitted work). I.K. has served on the scientific advisory board for Abbott and is a stockholder of Siemens.

#### **Supplementary Material**

Supplementary Appendix Supplementary Table S1 Supplementary Table S2 Supplementary Table S3

#### References

- 1. Norman RE, Byambaa M, De R, et al. The long-term health consequences of child physical abuse, emotional abuse, and neglect: a systematic review and meta-analysis. PLoS Med 2012;9(11):e1001349; doi: 10.1371/ journal.pmed.1001349
- McKee AC, Alosco ML, Huber BR. Repetitive head impacts and chronic traumatic encephalopathy. Neurosurg Clin N Am 2016 Oct;27(4):529–535; doi: 10.1016/j.nec.2016.05.009
- Katz DI, Bernick C, Dodick DW, et al. National Institute of Neurological Disorders and Stroke Consensus Diagnostic Criteria for Traumatic Encephalopathy Syndrome. Neurology 2021;96(18):848–863; doi: 10 .1212/WNL.000000000011850
- Danielsen T, Hauch C, Kelly L, et al. Chronic traumatic encephalopathy (CTE)-type neuropathology in a young victim of domestic abuse. J Neuropathol Exp Neurol 2021;80(6):624–627; doi: 10.1093/jnen/nlab015

- Cherry JD, Esnault CD, Baucom ZH, et al. Tau isoforms are differentially expressed across the hippocampus in chronic traumatic encephalopathy and Alzheimer's disease. Acta Neuropathol Commun 2021;9(1):86; doi: 10 .1186/s40478-021-01189-4
- Brendel M, Barthel H, van Eimeren T, et al. Assessment of 18F-PI-2620 as a biomarker in progressive supranuclear palsy. JAMA Neurol 2020;77(11): 1408–1419; doi: 10.1001/jamaneurol.2020.2526
- Koerte IK, Hufschmidt J, Muehlmann M, et al. Cavum septi pellucidi in symptomatic former professional football players. J Neurotrauma 2016; 33(4):346–353; doi: 10.1089/neu.2015.3880
- Lepage C, Muehlmann M, Tripodis Y, et al. Limbic system structure volumes and associated neurocognitive functioning in former NFL players. Brain Imaging Behav 2019;13(3):725–734; doi: 10.1007/s11682-018-9895-z
- Zetterberg H, Blennow K. Fluid biomarkers for mild traumatic brain injury and related conditions. Nat Rev Neurol 2016;12(10):563–574; doi: 10 .1038/nrneurol.2016.127
- Shahim P, Gill JM, Blennow K, et al. Fluid biomarkers for chronic traumatic encephalopathy. Semin Neurol 2020;40(4):411–419; doi: 10.1055/s-0040-1715095

**Cite this article as:** Rueb M, Rauen K, Koerte IK, et al. Traumatic encephalopathy syndrome and tauopathy in a 19-year-old with child abuse. *Neurotrauma Reports* 2023:4(1):857–862. doi: 10.1089/ neur.2023.0078.

#### **Abbreviations Used**

- CSF = cerebrospinal fluid
- CTE = chronic traumatic encephalopathy
- $\mathsf{MRI} = \mathsf{magnetic} \ \mathsf{resonance} \ \mathsf{imaging}$
- NfL = neurofilament light chain
- PET = positron emission tomography
- $\mathsf{TES} = \mathsf{traumatic} \ \mathsf{encephalopathy} \ \mathsf{syndrome}$

# Publish in Neurotrauma Reports

Rigorous peer review

Immediate, unrestricted online access

Compliance with open access mandates

## Neurotrauma Reports

- Highly indexedTargeted email marketing

Authors retain copyright

# liebertpub.com/neur