

752-10

Volume 142

July 1989

Number 1

The Journal of UROLOGY®

Official Journal of the American Urological Association, Inc.
Founded In 1917 By Hugh Hampton Young



Annual Meeting, American Urological Association, Inc., New Orleans, Louisiana, May 13-17, 1990

113

51061-283

CONTENTS

NUMBER 1, JULY

CLINICAL UROLOGY

Review Article

- Multiple Primary Malignant Neoplasms in Genitourinary Tract: Occurrence and Etiology. *H. Matzkin and Z. Braf* 1

Original Articles

- Effect of Adrenal Surgery on Plasma Atrial Natriuretic Factor and Sodium Escape Phenomenon in Patients With Primary Aldosteronism. *T. Nakada, H. Furuta, T. Katayama, H. Sumiya and J. Shimazaki* 13
- Clinical Efficacy of ^{99m}Tc-Mercaptoacetyl-glycine Kit Formulation in Routine Renal Scintigraphy. *R. P. duCret, R. J. Boudreau, R. Gonzalez, R. Carpenter, J. Tennison and C. C. Kuni* 19
- Microvascular Reconstructive "Bench" Surgery for Donor Kidneys Before Transplantation: Techniques and Results. *J. L. Chin* 23
- Cyclosporine Versus Azathioprine: Review of 200 Consecutive Cadaver Renal Transplant Recipients. *K. A. Kropp, C. Wolfe, J. S. Jhunjhunwala and S. H. Selman* 28
- Ureteral Stenting During Extracorporeal Shock Wave Lithotripsy: Help or Hindrance. *G. M. Preminger, M. C. Kettelhut, S. L. Elkins, J. Seger and C. D. Fetner* 32
- Ureteral Stones: Results of Primary In Situ Extracorporeal Shock Wave Lithotripsy. *D. Holden and P. N. Rao* 37
- Flexible Ultrasonic Lithotripter and Fiberoptic Ureterorenoscope: New Approach to Ureteral Calculi. *E. Higashihara and Y. Aso* 40
- Hyperbaric Oxygen: Primary Treatment of Radiation-Induced Hemorrhagic Cystitis. *J. P. Weiss and E. C. Neville* 43
- Continent Urostomy With Hydraulic Ileal Valve in 136 Patients: 13 Years of Experience. *A. Benckroun, N. Essakalli, M. Faik, M. Marzouk, M. Hachimi and T. Abakka* 46
- Technique for Immediate Realignment and Catheterization of Disrupted Prostatomembranous Urethra. *M. K. Gelbard, A. M. Heyman and P. Weintraub* (Editorial Comments by J. W. McAninch and T. D. Allen) 52
- Erectile Dysfunction in Hypertensive Men: Sleep-Related Erections, Penile Blood Flow and Musculovascular Events. *I. Karacan, P. J. Salis, M. Hirshkowitz, R. E. Borreson, E. Narter and R. L. Williams* 56
- Evaluation of Azospermic Patient. *J. P. Jarow, M. A. Espeland and L. I. Lipshultz* 62
- Ultrasound Guided Transrectal Core Biopsies of Palpably Abnormal Prostate. *K. K. Hodge, J. E. McNeal and T. A. Stamey* 66
- Random Systematic Versus Directed Ultrasound Guided Transrectal Core Biopsies of Prostate. *K. K. Hodge, J. E. McNeal, M. K. Terris and T. A. Stamey* (Editorial Comments by D. F. Paulson and M. I. Resnick) 71
- Appearance of Prostate Cancer on Transrectal Ultrasonography: Correlation of Imaging and Pathological Examinations. *K. Shinohara, T. M. Wheeler and P. T. Scardino* 76
- Identification of Transitional Cell Carcinoma of Prostate in Bladder Cancer Patients: Prospective Study. *D. P. Wood, Jr., J. E. Montie, J. E. Pontes and H. S. Levin* 83
- Risk Factors for Perineal Seeding of Prostate Cancer After Needle Biopsy. *J. W. Moul, B. J. Miles, S. J. Skoog and D. G. McLeod* 86
- High Dose Ketoconazole for Treatment of Hormone Refractory Metastatic Prostate Carcinoma: 16 Cases and Review of Literature. *S. J. Jubelirer and T. Hogan* 89

Urologists At Work

- Experience With New Self-Retaining Intraurethral Catheter in Patients With Urinary Retention: Preliminary Report. *I. Nissenkorn* 92
- Colpovesical Neck Suspension for Correction of Female Stress Urinary Incontinence. *A. Abbassian* 95

Urological Neurology and Urodynamics

- Urodynamic Investigation of Ileal Conduit: Upper Tract Dilatation and Effects of Revision of Conduit. *D. E. Neal* 97
- Effect of Intrathecal Baclofen on Bladder and Sphincter Function. *J. B. Nanninga, F. Frost and R. Penn* 101

Pediatric Articles

- Immature Renal Tissue in Inguinal Canal. *S. Saito, I. Higa, Y. Koyama, T. Hatano, M. Hayakawa, A. Osawa and T. Toda* 106
- Laparoscopy: Its Selected Use in Patients With Unilateral Nonpalpable Testis After Human Chorionic Gonadotropin Stimulation. *M. J. Naslund, J. P. Gearhart and R. D. Jeffs* (Editorial Comment by S. J. Kogan) 108

Case Reports

Infertility in Man With 21-Hydroxylase Deficient Congenital Adrenal Hyperplasia. <i>H. A. Mirsky and J. H. Hines</i>	111
Xanthogranulomatous Pyelonephritis and Amyloidosis: Rare Association. <i>B. B. Garber, M. Cendron, R. Cohen and K. E. Whitmore</i>	114
Translocation t(9;11)(p23;q12): Primary Chromosomal Change in Renal Oncocytoma. <i>T. A. Walter, R. D. Pennington, H.-J. H. Decker and A. A. Sandberg</i>	117
Giant Cell Reparative Granuloma of Bladder Associated With Transitional Cell Carcinoma. <i>S. Lidgi, O. M. Embon, H. Turani and A. I. Sazbon</i>	120
Leukemia of Penis. <i>F. P. Begun, J. Derus, B. Toorkey and U. Almagro</i>	123
Segmental Infarct of Testis Due to Hypersensitivity Angiitis. <i>H. M. Baer, W. L. Gerber, A. R. Kendall, J. L. Locke and P. B. Putong</i>	125
Testicular Seminoma Associated With Acquired Immunodeficiency Syndrome and Acquired Immunodeficiency Syndrome Related Complex. <i>M. C. Palmer, D. R. Mador and P. M. Venner</i>	128
Malignant Fibrous Histiocytoma of Spermatic Cord. <i>M. J. F. M. de Bruin, R. C. M. Pelger, W. S. Meijer and R. W. M. Giard</i>	131
Benign Prostatic Hyperplasia in Patient Castrated in Youth. <i>M. Yokoyama, N. Seki, M. Tamai and M. Takeuchi</i>	134
Symptomatic Urogenital Manifestations of Polyarteritis Nodosa and Churg-Strauss Angiitis: Analysis of 8 of 165 Patients. <i>N. Azar, L. Guillevin, L. T. Huong Du, G. Herreman, A. Meyrier and P. Godeau</i>	136

Special Communication

KUH Notes. <i>G. E. Striker</i>	139
---------------------------------------	-----

Letters to the Editor

Alternative Agents for Hypercalciuria. <i>M. Lee and R. Sharifi</i>	140
Re: Ureteroneocystostomy in Renal Transplantation: Simple Transvesical Technique, by R. Witherington, D. C. Benson and A. L. Humphries, Jr. <i>D. A. Hatch and J. M. Barry</i>	140
Re: Diagnosis of Neoplasia in Patients With Asymptomatic Microscopic Hematuria: Decision Analysis, by H. L. Corwin and M. D. Silverstein. <i>J. P. Britton</i>	141
Re: Wilms Tumor: Past, Present, Future, by H.-G. J. Mesrobian. <i>R. M. Moldwin, M. A. Rich and P. D. Nisen</i>	141
Re: Serious Complication of Vesical Ether Instillation: Ether Cystitis, by B. Gattegno, F. Michel and Ph. Thibault. <i>F. Aragona and L. Giambromi</i>	141
Re: Implantation of Model AMS 700 Penile Prosthesis: Long-Term Results, by W. L. Furlow, B. Goldwasser and J. C. Gundian. <i>D. C. Merrill</i>	141
Re: Small Bowel Obstruction Secondary to Migration of Inflatable Penile Prosthesis Reservoir: Recognition and Prevention, by R. P. Nelson, Jr. <i>M. M. Walther and D. P. O'Brien, III</i>	141
Re: Men With Congenital Absence of Vas Deferens Often Have Seminal Vesicles, by M. Goldstein and S. Schlossberg. <i>A. H. Horan</i>	142

INVESTIGATIVE UROLOGY

This Month in Investigative Urology: Clinical Implications of Oncogenes. <i>W. C. DeWolf</i>	144
Differential Hypomethylation of c-MYC Protooncogene in Bladder Cancers at Different Stages and Grades. <i>L. del Senno, I. Maestri, R. Piva, S. Hanau, A. Reggiani, A. Romano and G. Russo</i>	146
Cystometric Evidence That Capsaicin-Sensitive Nerves Modulate Afferent Branch of Micturition Reflex in Humans. <i>C. A. Maggi, G. Barbanti, P. Santicioli, P. Beneforti, D. Misuri, A. Meli and D. Turini</i>	150
Electrohydraulic Shock Wave Induced Renal Injury. <i>F. P. Begun, R. K. Lawson, C. M. Kearns and T. M. Tieu</i>	155
Enhanced Antitumor Effects of Recombinant Human Tumor Necrosis Factor Plus VP-16 on Metastatic Renal Cell Carcinoma in Xenograft Model. <i>J. K. Burgers, F. F. Marshall and J. T. Isaacs</i>	160
Synergistic Enhancement of Efficacy of Bioreductively Activated Alkylating Agent RSU-1164 in Treatment of Prostatic Cancer by Photodynamic Therapy. <i>J. M. Henry and J. T. Isaacs</i>	165
Spinal Anesthesia and Electroerection in Dogs and Monkeys. <i>S. C. Mueller, S. Aboseif, M. R. Fahey, T. F. Lue and E. A. Tanagho</i>	171
Identification of Hemoglobin and Two Serine Proteases in Acid Extracts of Calcium Containing Kidney Stones. <i>T. E. Petersen, I. Thøgersen and S. E. Petersen</i>	176
Vascular Anatomy of Cavernous Body of Green Monkeys. <i>K. Fugleholm, H. Schmalbruch and G. Wagner</i>	181
Effect of Adrenergic Agents on Urethral Pressure and Urethral Compliance Measurements in Dog Proximal Urethra. <i>T. Harada, T. Kumazaki, T. Kigure, K. Etori and S. Tsuchida</i>	189
Plasminogen Activators in Human Prostate Cancer Cell Lines and Tumors: Correlation With Aggressive Phenotype. <i>F. D. Gaylis, H. N. Keer, M. J. Wilson, H. C. Kwaan, A. A. Sinha and J. M. Kozlowski</i>	193
Renal Injury and Recovery in Partial Ureteric Obstruction. <i>A. L. Leahy, P. C. Ryan, G. M. McEntee, A. C. Nelson and J. M. Fitzpatrick</i>	199
Comparison of Muscarinic Cholinergic and Alpha Adrenergic Receptors in Canine Ileum, Colon, Intestinal Urinary Reservoirs and Bladder. <i>H. Lapor, J. Mohler, M. Baumann and E. Shapiro</i>	204

UROLOGICAL SURVEY

Benign and Malignant Neoplasms of Prostate	210
Imaging	213
Pediatric Urology	217
Perioperative Care	226
Urinary Tract Infection	230
Book Reviews	235
News and Announcements	237

NUMBER 2, PART 1, AUGUST

CLINICAL UROLOGY

Review Article

Carcinoma In Situ of Testis. <i>Y. Reinberg, J. C. Manivel and E. E. Fraley</i>	243
---	-----

Original Articles

Orthotopic Renal Transplant and Results in 139 Consecutive Cases. <i>J. M. Gil-Vernet, A. Gil-Vernet, A. Caralps, P. Carretero, R. Talbot-Wright, J. Andreu and J. A. Campos</i>	248
Phase II Study of Recombinant Interferon Alpha-2A and Vinblastine in Advanced Renal Cell Carcinoma. <i>J. H. Schornagel, J. Verweij, W. W. ten Bokkel Huinink, J. G. M. Klijn, P. H. M. de Mulder, F. M. J. Debruyne, W. A. van Deijk, K. Roozendaal, T. C. Kok, K. H. N. Veenhof, J. Berkel and A. T. van Oosterom</i>	253
Caliceal Colic: Fact or Fiction. <i>J. A. Fernandez and C. C. Carson</i>	257
Short-Term Changes of Laboratory Values After Extracorporeal Shock Wave Lithotripsy: Comparative Study. <i>G. Haupt, A. Haupt, J. M. Donovan, G. W. Drach and C. Chaussy</i>	259
Role of Open Stone Surgery Since Extracorporeal Shock Wave Lithotripsy. <i>D. G. Assimos, W. H. Boyce, L. H. Harrison, D. L. McCullough, R. L. Kroovand and K. R. Sweat</i> (Editorial Comment by J. Y. Gillenwater)	263
Atrial Natriuretic Peptide in Patients With Obstructive Uropathy. <i>F. A. Gulmi, U. M. M. Mooppan, S.-Y. Chou and H. Kim</i>	268
Functional Outcome of Pyeloplasty for Ureteropelvic Junction Obstruction: Prospective Study in 30 Consecutive Cases. <i>P. H. O'Reilly</i>	273
High Failure Rate of Indwelling Ureteral Stents in Patients With Extrinsic Obstruction: Experience at 2 Institutions. <i>S. G. Docimo and W. C. DeWolf</i>	277
Carcinoma of Ureter: Clinicopathologic Study of 49 Cases. <i>C. Anderström, S. L. Johansson, S. Pettersson and L. Wahlqvist</i>	280
Prognostic Factors for Recurrence and Followup Policies in Treatment of Superficial Bladder Cancer: Report From British Medical Research Council Subgroup on Superficial Bladder Cancer (Urological Cancer Working Party). <i>M. K. B. Parmar, L. S. Freedman, T. B. Hargreave and D. A. Tolley</i> (Editorial Comment by H. W. Herr)	284
M-VAC (Methotrexate, Vinblastine, Doxorubicin and Cisplatin) Chemotherapy for Transitional Cell Carcinoma: Princess Margaret Hospital Experience. <i>I. Tannock, M. Gospodarowicz, J. Connolly and M. Jewett</i> (Editorial Comment by W. F. Whitmore, Jr.)	289
Clinical and Urodynamic Features of New Intestinal Urinary Sphincter for Continent Urinary Diversion. <i>S. A. Koff, C. Cirulli and H. A. Wise</i> (Editorial Comment by R. G. Rowland)	293
Augmentation Cystoplasty and Artificial Genitourinary Sphincter. <i>L. R. Strawbridge, S. A. Kramer, O. A. Castillo and D. M. Barrett</i> (Editorial Comments by A. D. Perlmutter and E. J. McGuire)	297
Management of Urinary Incontinence After Prostatectomy With Artificial Urinary Sphincter. <i>J. L. Marks and J. K. Light</i>	302
Microsurgical Penile Revascularization Using Central Corporeal Penile Artery. <i>J. W. Konnak and D. A. Ohl</i>	305
Clinical Application of Aspiration Deoxyribonucleic Acid Flow Cytometry to Neurologically Impaired Men Entering Electroejaculation Program. <i>W. J. G. Hellstrom, A. R. Stone, A. D. Deitch and R. W. deVere White</i>	309
Study of Post-Orchiectomy Surveillance in Stage I Testicular Seminoma. <i>G. M. Thomas, J. F. Sturgeon, R. Alison, M. Jewett, S. Goldberg, L. Sugar, D. Rideout, M. K. Gospodarowicz and W. Duncan</i> (Editorial Comment by J. P. Richie)	313
Perioperative Antibiotic Prophylaxis for Transurethral Resection of Prostate: Is It Justifiable? <i>A. M. Houle, I. Mokhless, N. Sarto and M. M. Elhilali</i>	317
Risk of Distant Metastases After Transurethral Resection of Prostate Versus Needle Biopsy in Patients With Localized Prostate Cancer. <i>R. B. Meacham, P. T. Scardino, G. S. Hoffman, J. D. Easley, J. H. Wilbanks and C. E. Carlton, Jr.</i>	320
Identification of Residual Cancer in Prostate Following Radiation Therapy: Role of Transrectal Ultrasound Guided Biopsy and Prostate Specific Antigen. <i>J. N. Kabalin, K. K. Hodge, J. E. McNeal, F. S. Freiha and T. A. Stamey</i> (Editorial Comment by W. U. Shipley)	326
Prognostic Significance of Lymph Nodal Metastases in Prostate Cancer. <i>L. A. Gervasi, J. Mata, J. D. Easley, J. H. Wilbanks, C. Seale-Hawkins, C. E. Carlton, Jr. and P. T. Scardino</i> (Editorial Comments by W. J. Catalona and D. F. Paulson)	332

Role of Surgical Management for Symptomatic Spinal Cord Compression in Patients With Metastatic Prostate Cancer. <i>D. A. Shoskes and R. G. Perrin</i>	337
--	-----

Urological Neurology and Urodynamics

Neural Stimulation for Control of Voiding Dysfunction: Preliminary Report in 22 Patients With Serious Neuropathic Voiding Disorders. <i>E. A. Tanagho, R. A. Schmidt and B. R. Orvis</i> (Editorial Comment by A. J. Wein)	340
--	-----

Pediatric Articles

Multilocular Cyst (Multilocular Cystic Nephroma) of Kidney: Report of 2 Cases With Unusual Mode of Presentation. <i>A. M. Thijssen, B. Carpenter, C. Jiminez and J. Schillinger</i>	346
Piezoelectric Extracorporeal Shock Wave Lithotripsy in Children. <i>M. Marberger, C. Turk and I. Steinkogler</i>	349
Ureteropelvic Junction Obstruction Associated With Ureteral Hypoplasia. <i>T. D. Allen and D. A. Husmann</i> (Editorial Comment by G. W. Kaplan)	353
Value of Sonography in True Complete Diphallia. <i>L. Marti-Bonmati, F. Menor, J. Gomez, H. Cortina and F. Garcia Ibarra</i>	356
Testicular Carcinoma In Situ Associated With Rhabdomyosarcoma of Spermatic Cord. <i>M. Nistal, C. Fachal and R. Paniagua</i>	358
Hyperammonemic Encephalopathy: Complication Associated With Prune Belly Syndrome. <i>D. A. Diamond, A. Blight and P. G. Ransley</i>	361

Case Reports

Conservative Treatment of Renal Allograft Rupture Using Polyglactin 910 Mesh and Gelatin Resorcin Formaldehyde Glue. <i>D. K. Chopin, C. C. Abbou, H. B. Lottmann, Z. Popov, Ph. R. Lang, C. L. Buisson, D. Belghiti, M. Colombel and J. M. Auvert</i>	363
Scrotal Incarceration of Ureter With Crossed Renal Ectopia: Case Report and Literature Review. <i>M. S. Rocklin, K. N. Apelgren, C. A. Slomski and S. J. Kandzari</i>	366
2,8-Dihydroxadenine Urolithiasis: Report of Case in Woman in United States. <i>A. E. LaMontagne, Jr.</i>	369
Intermittent Difficulty With Catheterization of Indiana Continent Urinary Reservoir: Use of Flexible Ureteroscope. <i>J. L. Chin and I. K. Ferguson</i>	371
Pseudodiverticulum of Bladder: Unusual Complication of Pelvic Trauma. <i>E. Lastarria, M. Choudhury, M. Eshghi and J. C. Addonizio</i>	372
Squamous Cell Bladder Carcinoma With Karyotypic Abnormalities Reminiscent of Transitional Cell Carcinoma. <i>R. Lundgren, P. Elfving, S. Heim, U. Kristoffersson, N. Mandahl and F. Mitelman</i> (Editorial Comment by M. M. Lieber)	374
Bladder Neoplasms Associated With Augmentation Cystoplasty: Report of 2 Cases and Literature Review. <i>J. Golomb, C. G. Klutke, K. J. Lewin, W. E. Goodwin, J. B. deKernion and S. Raz</i>	377
Modification of Anterior Perineal Transanorectal Approach for Complicated Prostatic Urethrectal Fistula Repair. <i>D. D. Venable</i> (Editorial Comment by J. Jordan)	381

INVESTIGATIVE UROLOGY

Immunotherapy for Murine Bladder Tumor With New Human Recombinant Tumor Necrosis Factor (rTNF-S), VP-16 and Hyperthermia. <i>T. Izumi, T. Yazaki, M. Waku and G.-I. Soma</i>	386
Effect of Liposome Encapsulated Antineoplastic Agents on Transitional Cell Carcinoma in Tissue Culture. <i>R. B. Egerdie, G. Reid and J. Trachtenberg</i>	390
Suppression of Leukocyte Function and Intracellular Content of ATP in Hyperosmotic Condition Comparable to Renal Medulla. <i>T. Matsumoto, J. Kumazawa and P. van der Auwera</i>	399
Local and Systemic Effects of Chronic Intracavernous Injection of Papaverine, Prostaglandin E1 and Saline in Primates. <i>S. R. Aboseif, J. Breza, R. J. L. H. Bosch, F. Benard, C. G. Stief, W. Stackl, T. F. Lue and E. A. Tanagho</i>	403
Pharmacological Responses of Rabbit Urinary Bladder After Subtotal Cystectomy. <i>A. T.-L. Lin, K. Kato, F. Monson, A. J. Wein and R. M. Levin</i>	409
Histologic Analysis of Orchiopexy in Cryptorchid Rabbit Model. <i>J. L. Pryor, G. S. Hurt, D. Caloras, T. T. Turner, C. J. Flickinger and S. S. Howards</i>	413
Denervation Supersensitivity of Rabbit Urinary Bladder to Calcium Ion. <i>M. Saito, M. Gotoh, K. Kato and A. Kondo</i>	418
Predictive Value of Repeated Urine Cell Culture in Soft Agar for Recurrences of Transitional Cell Carcinoma. <i>W. J. Kirkels, W. F. J. Feitz, W. A. M. Verhagen-Derks, C. J. Herman and F. M. J. Debruyne</i>	422
Rationale for Immunotoxin Therapy of Metastatic Prostate Carcinoma Formatted as Multi-Stage Delivery System. <i>K. S. Webb, S. H. M. Poulton, S. N. Liberman and P. J. Walther</i>	425
Acoustic and Plasma Guided Lasertripsy (APGL) of Urinary Calculi. <i>K. M. Bhatta, D. Rosen, G. M. Watson and S. P. Dretler</i>	433
Autoradiographic Analysis of Alpha-Adrenoceptors and Muscarinic Cholinergic Receptors in Hyperplastic Human Prostate. <i>S. James, C. R. Chapple, M. I. Phillips, P. M. Greengrass, M. J. Davey, R. T. Turner-Warwick, E. J. G. Milroy and G. Burnstock</i>	438
Suggestions for Consultants	445

UROLOGICAL SURVEY

Principles of Oncology and Immunology, and Tumors of Bladder, Penis and Urethra	448
Male Infertility	453
Sexual Function and Dysfunction	458
Renal Calculi	462
Renal Tumors, Retroperitoneum, Ureter, and Diversion and Reconstruction	467

Information for Authors	471
--------------------------------------	-----

NUMBER 2, PART 2, AUGUST

Tumors

Mortality in Pediatric Paratesticular Rhabdomyosarcoma: Multivariate Analysis. <i>M. P. LaQuaglia, F. Ghavimi, G. Heller, H. Herr, L. R. Mandell, M. Corbally, S. Hajdu and P. Exelby</i>	473
Cellular Congenital Mesoblastic Nephroma: What Are Options. <i>T. S. Gormley, S. J. Skoog, R. V. Jones and D. Maybee</i>	479
Wilms Tumorlet, Nodular Renal Blastema and Multicystic Renal Dysplasia. <i>J. E. Dimmick, H. W. Johnson, G. U. Coleman and M. Carter</i>	484
Nodular Renal Blastema in Multicystic Kidney. <i>H. N. Noe, J. H. Marshall and O. P. Edwards</i>	486
Discussion	489

Vesicoureteral Reflux

Coexisting Ureteropelvic Junction Obstruction and Vesicoureteral Reflux: Diagnostic and Therapeutic Implications. <i>J. G. Hollowell, H. G. Altman, H. McC. Snyder, III and J. W. Duckett</i>	490
Vesicoureteral Reflux and Voiding Dysfunction: Prospective Study. <i>H. Seruca</i>	494
Open Versus Endoscopic Surgery in Treatment of Vesicoureteral Reflux. <i>S. Brown</i>	499
Discussion	501

Augmentation/Diversion/Surgical Incontinence

Compatibility of Enterocystoplasty and Artificial Urinary Sphincter. <i>R. Gonzalez, D. H. Nguyen, N. Koleilat and A. A. Sidi</i>	502
Bladder Autoaugmentation: Early Clinical Experience. <i>P. C. Cartwright and B. W. Snow</i>	505
Nutritional Consequences of Bowel Segments in Lower Urinary Tract. <i>D. A. Canning, J. A. Perman, R. D. Jeffs and J. P. Gearhart</i>	509
Artificial Sphincter AS800 in Congenital Urinary Incontinence. <i>R. Gonzalez, N. Koleilat, C. Austin and A. A. Sidi</i>	512
Use of Rectus Fascia to Manage Urinary Incontinence. <i>S. B. Bauer, C. A. Peters, A. H. Colodny, J. Mandell and A. B. Retik</i>	516
Discussion	520

Exstrophy/Ectopic Ureter/Ureterocele

Closure of Exstrophic Bladder: Evaluation of Factors Leading to its Success and its Importance on Urinary Continence. <i>D. A. Husmann, G. A. McLorie and B. M. Churchill</i>	522
Bladder Exstrophy: Increase in Capacity Following Epispadias Repair. <i>J. P. Gearhart and R. D. Jeffs</i>	525
Splitting Pubis for Exposure in Difficult Reconstructions for Incontinence. <i>C. A. Peters and W. H. Hendren</i>	527
Surgery for Duplex Kidneys With Ectopic Ureters: Ipsilateral Ureteroureterostomy Versus Polar Nephrectomy. <i>F. L. Smith, E. L. Ritchie, M. Maizels, M. R. Zaontz, W. Hsueh, W. E. Kaplan and C. F. Firlit</i> ..	532
Individualized Treatment of Ureteroceles. <i>R. M. Decter, D. R. Roth and E. T. Gonzales</i>	535
Ectopic Ureteroceles: Surgical Management With Preservation of Continence—Review of 60 Cases. <i>H. C. Scherz, G. W. Kaplan, M. G. Packer and W. A. Brock</i>	538
Discussion	542

Pediatric Urology Medal

J. Herbert Johnston Tribute. <i>K. I. Glassberg</i>	544
---	-----

Undescended Testes/Intersex

Postnatal Testicular Maldevelopment in Unilateral Cryptorchidism. <i>D. S. Huff, F. Hadziselimovic, H. McC. Snyder, III, J. W. Duckett and M. A. Keating</i>	546
Recovery of Testicular Blood Flow Following Ligation of Testicular Vessels. <i>J. A. Pascual, J. Villanueva-Meyer, E. Salido, R. M. Ehrlich, I. Mena and J. Rajfer</i>	549
Orchiopexy: Experimental Study of Effect of Surgical Technique on Testicular Histology. <i>M. F. Bellinger, H. Abromowitz, S. Brantley and G. Marshall</i>	553
Significance of Epididymal and Ductal Anomalies Associated With Testicular Maldevelopment. <i>B. Gill, S. Kogan, S. Starr, E. Reda and S. Levitt</i>	556
Cryptorchidism, Orchiopexy and Infertility: Critical Long-Term Retrospective Analysis. <i>M. Cendron, M. A. Keating, D. S. Huff, C. E. Koop, H. McC. Snyder, III and J. W. Duckett</i>	559
Phallic Reconstruction in Cloacal Exstrophy. <i>D. A. Husmann, G. A. McLorie and B. M. Churchill</i>	563
New 1-Stage Procedure for Clitorovaginoplasty in Severely Masculinized Female Pseudohermaphrodites. <i>G. Passerini-Glazel</i>	565

Small Penis and Male Sexual Role. <i>J. M. Reilly and C. R. J. Woodhouse</i>	569
Discussion	572
Ureteropelvic Junction Obstruction/Varicocele/Infertility/Neurogenic Bladder	
Pyeloplasty in Young Infant. <i>J. J. Wolpert, J. R. Woodard and T. S. Parrott</i>	573
Priorities in Urinary Diversion Following Pyeloplasty. <i>M. Wollin, P. G. Duffy, D. A. Diamond, J. Aguirre, B. S. Ratta and P. G. Ransley</i>	576
Adolescent Varicocele: Objective Indications for Treatment. <i>E. J. Kass, J. E. Freitas and J. B. Bour</i>	579
Testicular and Vascular Changes in Children and Adults With Varicocele. <i>F. Hadziselimovic, B. Herzog, B. Liebundgut, P. Jenny and M. Buser</i>	583
Sexual Function and Fertility in Patients Treated for Posterior Urethral Valves. <i>C. R. J. Woodhouse, J. M. Reilly and G. Bahadur</i>	586
Unrecognized Neuropathic Bladder of Infancy. <i>S. B. Bauer, F. M. Dyro, C. Krarup, A. H. Colodny, J. Mandell and A. B. Retik</i>	589
Sonographic Evaluation and Conservative Management of Newborns With Myelomeningocele and Hydro-nephrosis. <i>D. Erickson, T. Bartholomew and A. Marlin</i>	592
Muscarinic Cholinergic Receptors in Normal Pediatric and Myelodysplastic Bladders. <i>D. I. Gup, M. Baumann, H. Lepor and E. Shapiro</i>	595
Intravesical Transurethral Bladder Stimulation to Increase Bladder Capacity. <i>W. E. Kaplan, T. W. Richards and I. Richards</i>	600
Discussion	603
Stones/Lithotripsy/Research	
Etiological Factors in Pediatric Stone Recurrence. <i>D. A. Diamond, M. Menon, P. H. Lee, A. M. K. Rickwood and J. H. Johnston</i>	606
Long-Term Results of Extracorporeal Shock Wave Lithotripsy in Children. <i>R. J. M. Nijman, K. Ackaert, R. J. Scholtmeijer, T. W. T. M. Lock and F. H. Schröder</i>	609
Development of In Vitro Model for Disruption of Extracellular Matrix Components in Study of Congenital Renal Parenchymal Dysmorphism. <i>S. C. Howe, W. J. Cromie and N. W. Kaye</i>	612
Role of Superoxide Dismutase in Pathogenesis of Pyelonephritis: Immunological Localization of Superoxide Dismutase in Human Renal Tissues. <i>W. R. Strand, I. Sesterhenn and H. G. Rushton</i>	616
Discussion	619
Hypospadias	
Modified Meatal Advancement and Glanduloplasty (Arap Hypospadias Repair): Experience in 31 Pa-tients. <i>H. C. Scherz, G. W. Kaplan and M. G. Packer</i>	620
Laser Welding of Pedicled Flap Skin Tubes. <i>D. T. Mininberg, R. E. Sosa, G. Neidt and C. Poe</i>	623
Complications of Bladder Mucosal Graft. <i>R. M. Ehrlich, E. F. Reda, M. A. Koyale, S. J. Kogan and S. B. Levitt</i>	626
Urethral Replacement With Tunica Vaginalis: Pilot Study. <i>A. E. Khoury, M. E. Olson, G. A. McLorie and B. M. Churchill</i>	628
Discussion	631
Hydronephrosis/Megaureter/Fetal Urology	
Constant Pressure Perfusion: Method to Determine Obstruction in Upper Urinary Tract. <i>P. W. Woodbury, M. E. Mitchell, D. M. Scheidler, M. C. Adams, R. C. Rink and A. McNulty</i>	632
Changing Concepts in Management of Primary Obstructive Megaureter. <i>M. A. Keating, J. Escala, H. McC. Snyder, III, S. Heyman and J. W. Duckett</i>	636
Congenital Obstructed Megaureters in Early Infancy: Diagnosis and Treatment. <i>C. A. Peters, J. Mandell, R. L. Lebowitz, A. H. Colodny, S. B. Bauer, W. H. Hendren and A. B. Retik</i>	641
Urinary Obstruction Reduces Glomerulogenesis in Developing Kidney: Model in Rabbit. <i>K. T. McVary and M. Maizels</i>	646
Serial Renal Function in Ovine Model of Unilateral Fetal Urinary Tract Obstruction. <i>R. M. Ward, N. T. Starr, B. W. Snow, M. F. Bellinger, T. J. Pysher and R. J. Zaino</i>	652
Pulmonary Development in Fetal Lamb With Severe Bladder Outlet Obstruction and Oligohydramnios: Morphometric Study. <i>S. G. Docimo, T. Luetic, R. K. Crone, P. Davies, L. Reid, A. B. Retik and J. Mandell</i>	657
Fate of Infant Kidneys With Fetal Hydronephrosis But Initially Normal Postnatal Sonography. <i>S. W. Dejter, Jr. and M. D. Gibbons</i>	661
Prenatal Fetal Adrenal Suppression Following In Utero Diagnosis of Congenital Adrenal Hyperplasia. <i>E. Shapiro, J. V. Santiago and J. P. Crane</i>	663
Discussion	667

CLINICAL UROLOGY**Review Article**

Cystinuria: Review of Pathophysiology and Management. <i>A. Singer and S. Das</i>	669
---	-----

Original Articles

- Extracorporeal Shock Wave Lithotripsy Monotherapy: Experience With Piezoelectric Second Generation Lithotripter in 642 Patients. *S. C. Kim, Y. T. Moon and K. D. Kim* 674
- Clinical Experience Using Wolf Piezolith Device at 2 British Stone Centers. *W. G. Bowscher, S. Carter, T. Philp, C. Hudd, M. J. Kellett, H. N. Whitfield and J. E. A. Wickham* 679
- Extracorporeal Shock Wave Lithotripsy Treatment of Calculi in Horseshoe Kidneys. *J. E. Smith, K. N. Van Arsdalen, P. M. Hanno and H. M. Pollack* 683
- Selective Elevation of Urinary Enzyme Levels After Extracorporeal Shock Wave Lithotripsy. *D. G. Assimos, W. H. Boyce, E. G. Furr, M. A. Espeland, R. P. Holmes, L. H. Harrison, R. L. Kroovand and D. L. McCullough* 687
- Renal Transplantation Using Cyclosporine With and Without Regard to HLA Matching: Randomized Prospective Unicenter Study. *P. Harfmann, R. Dittmer, R. Busch, R. Arndt, H. Krämer-Hansen and H. Huland* 691
- Recent Results of Cadaver Kidney Retransplantation. *C. L. Jackson, A. C. Novick, S. B. Streem, D. Steinmuller, R. Cunningham, E. Hodge and K. Badhwar* 694
- Cytogenetics of Bilateral Renal Cell Carcinoma. *D. J. Weaver, K. Michalski and J. H. Miles* (Editorial Comment by M. M. Lieber) 697
- Use of Magnetip Double-J Ureteral Stent in Urological Practice. *J. N. Macaluso, Jr., J. S. Deutsch, J. R. Goodman, R. A. Appell, L. J. Prats, Jr. and P. Wahl* 701
- Nonintubated Anderson-Hynes Repair of Ureteropelvic Junction Obstruction in 60 Patients. *D. H. Nguyen, H. Aliabadi, C. J. Ercole and R. Gonzalez* 704
- Split-Cuff Ureteral Nipple Reimplantation Technique: Reliable Reflux Prevention From Bowel Segments. *A. R. Stone and J. P. A. MacDermott* 707
- Endoscopic Correction of Vesicoureteral Reflux in Renal Transplant Candidate. *C. L. Jackson, R. Kay, P. Bretan, A. C. Novick and D. Steinmuller* (Editorial Comment by L. H. W. Banowsky) 710
- Four-Corner Bladder and Urethral Suspension for Moderate Cystocele. *S. Raz, C. G. Klutke and J. Golomb* 712
- One of 8 Women With Bladder Neoplasia May Have Concomitant Gastrointestinal Pathology, Including Cancer. *F. Hartveit and B. O. Maehle* 716
- Long-Term Results of Intravesical Bacillus Calmette-Guerin Therapy for Superficial Bladder Cancer. *M. F. Sarosdy and D. L. Lamm* (Editorial Comment by H. W. Herr) 719
- Electrical Activity of Corpus Cavernosum During Flaccidity and Erection of Human Penis: New Diagnostic Method? *G. Wagner, T. Gerstenberg and R. J. Levin* 723
- Treatment of Impotence by Intrapenile Injections. Comparison of Papaverine Versus Papaverine and Phen-tolamine: Double-Blind, Crossover Trial. *E. J. Keogh, G. R. Watters, C. M. Earle, C. J. Carati, Z. S. Wisniewski, A. G. S. Tulloch and D. J. Lord* 726
- Negative Pressure Devices in Implanted Penile Prosthesis Population. *J. W. Moul and D. G. McLeod* 729
- Combined Implantation of Artificial Sphincter and Penile Prosthesis. *B. G. Parulkar and D. M. Barrett* 732
- Erosion of Penile Prostheses: Complication of Urethral Catheterization. *C. P. Steidle and J. J. Mulcahy* 736
- Peyronie's Disease: Surgical Experience and Presentation of Proximal Approach. *E. S. Cohen, J. D. Schmidt and C. L. Parsons* (Editorial Comments by J. N. Corriere, Jr. and C. J. Devine, Jr.) 740
- Elevation of Intratesticular and Scrotal Skin Surface Temperature in Men With Varicocele. *M. Goldstein and J.-F. Eid* 743
- Testicular Salvage and Age-Related Delay in Presentation of Testicular Torsion. *J. H. Barada, J. L. Weingarten and W. J. Cromie* 746
- Surgical Management of Undescended Testis: Retrospective Study of Potential Fertility in 274 Cases. *A. Okuyama, N. Nonomura, M. Nakamura, M. Namiki, H. Fujioka, H. Kiyohara, K. Matsumoto and T. Sonoda* 749
- Immunological Status of Patients Before and After Vasovasostomy as Determined by Immunobead Anti-sperm Antibody Test. *G. A. Broderick, R. Tom and R. D. McClure* 752
- Intraprostatic Spiral: New Device for Insertion With Patient Under Local Anesthesia and With Ultrasonic Guidance With 3 Months of Followup. *J. Nordling, H. H. Holm, P. Klarskov, K. K. Nielsen and J. T. Andersen* 756
- Deoxyribonucleic Acid Flow Cytometry of Benign Prostatic Disease. *A. D. Deitch, M. A. Strand and R. W. deVere White* (Editorial Comment by M. M. Lieber) 759
- Role of Perineural Space Invasion in Local Spread of Prostatic Adenocarcinoma. *A. Villers, J. E. McNeal, E. A. Redwine, F. S. Freiha and T. A. Stamey* 763
- Purple Urine Bags. *S. F. Dealler, P. W. Belfield, M. Bedford, A. J. Whitley and G. P. Mulley* 769
- Urological Manifestations of Acquired Immunodeficiency Syndrome. *B. J. Miles, M. Melser, R. Farah, N. Markowitz and E. Fisher* 771

Urologists At Work

- Approaches to Superior Calix: Renal Displacement Technique and Review of Options. *G. S. Karlin and A. D. Smith* (Editorial Comment by J. C. Hulbert) 774
- New Technique for Retrograde Stone Displacement in Tortuous Ureter Before Extracorporeal Shock Wave Lithotripsy. *J. L. Pryor and J. Y. Gillenwater* 778

Urological Neurology and Urodynamics

- Ambulatory Monitoring of Bladder and Detrusor Pressure During Natural Filling. *C. J. Griffiths, M. S. Assi, R. A. Styles, P. D. Ramsden and D. E. Neal* 780
- Effects of Transurethral Resection on Urodynamics of Prostatism. *H.-H. Meyhoff, D. M. Gleason and M. R. Bottaccini* 785

Pediatric Articles

- ^{99m}TcTechnetium-Dimercapto-Succinic Acid Renal Scanning and Excretory Urography in Diagnosis of Renal Scars in Children. *G. A. McLorie, H. Aliabadi, B. M. Churchill, J. M. Ash and D. L. Gilday* 790
- Long-Term Followup of 207 Patients With Bladder Exstrophy: Evolution in Treatment. *J. P. Connor, T. W. Hensle, J. K. Lattimer and K. A. Burbige* (Editorial Comments by S. A. Kramer and T. D. Allen) ... 793
- 47,XXY/48,XXY,+21 Chromosomal Mosaicism Presenting as Hypospadias With Scrotal Transposition. *T. Yamaguchi, R. Hamasuna, Y. Hasui, S. Kitada and Y. Osada* 797
- Total Ablation of Penis After Circumcision With Electrocautery: Method of Management and Long-Term Followup. *J. P. Gearhart and J. A. Rock* (Editorial Comment by G. W. Kaplan) 799
- Prune Belly Syndrome: Comprehensive Approach to Management. *M. E. Fallat, S. J. Skoog, A. B. Belman, G. Eng and J. G. Randolph* (Editorial Comment by R. M. Ehrlich) 802

Case Reports

- Maternal Functioning Adrenocortical Adenoma Causing Fetal Female Pseudohermaphroditism. *M. Miyata, M. Nishihara, S. Tokunaka and S. Yachiku* 806
- Renal Loss Following Extracorporeal Shock Wave Lithotripsy. *L. A. Donahue, C. A. Linke and J. M. Rowe* 809
- Bilateral Complete Ureteral Obstruction and Renal Insufficiency Secondary to Granulomatous Disease. *A. J. Casale, A. H. Balcom, R. G. Wells and M. J. Chusid* 812
- Serendipitous Diagnosis of Appendicovesical Fistula by Bone Scan. *M. E. Bigler, J. E. Wofford, S. M. Pratt and W. J. Stone* 815
- Successful Management of Small Cell Carcinoma of Bladder With Cisplatin and Etoposide. *M. P. Davis, M. S. N. Murthy, J. Simon, H. Wise and J. P. Minton* 817
- Endoscopic Management of Urethrovessical Anastomotic Obliteration Following Radical Retropubic Prostatectomy. *R. A. Appel and B. S. Levenson* 818
- Pulmonary Migration Following Periurethral Polytetrafluoroethylene Injection for Urinary Incontinence. *H. Claes, D. Stroobants, J. Van Meerbeek, E. Verbeken, D. Knockaert and L. Baert* 821
- Fournier's Gangrene in Hypersensitivity Vasculitis. *M. Sohn, D. Kistler, J. Kindler and W. Lutzeyer* 823
- Small Bowel Intussusception: Unusual Complication of Retroperitoneal Lymph Node Dissection. *J. B. Thrasher, D. W. Horne, M. J. Raife and J. N. Wettlaufer* 826
- Chronic Hemospermia Due to Müllerian Duct Cyst: Diagnosis by Magnetic Resonance Imaging. *P. Neustein, P. S. Hein and T. G. Goergen* 828

Letters to the Editor

- Re: Renal Sinus: Imaging Review and Proposed Nomenclature for Sinus Cysts, by E. S. Amis, Jr. and J. J. Cronan. *R. Vela-Navarrete* 829
- Re: Spontaneous Rupture of Renal Collecting System During Pregnancy: Successful Management With Temporary Ureteral Catheter, by J. E. Oesterling, R. E. Besinger and C. B. Brendler. *P. M. Papoff* ... 829
- Re: Bladder Irrigation With Chlorhexidine for Prevention of Urinary Infection After Transurethral Operations: Prospective Controlled Study, by A. J. Ball, T. W. Carr, W. A. Gillespie, M. Kelly, R. A. Simpson and P. J. B. Smith. *S. K. Saha, and P. J. B. Smith, R. A. Simpson, M. Stower and W. A. Gillespie* 829
- Re: Penile Pharmacocavernosography and Cavernosometry in Evaluation of Impotence, by J. J. Bookstein, K. Valji, L. Parsons and W. Kessler. *H. F. Reiss* 830
- Re: Priapism Associated With Trazodone Therapy, by C. C. Carson, III and R. D. Mino. *D. A. Fishbain* ... 831
- Re: Natural Course of Prostatic Carcinoma in Relation to Initial Cytological Grade, by J. Adolfsson and B. Fahraeus. *D. F. Gleason* 831
- Re: Management of Stage A Prostate Cancer With High Probability of Progression, by B. A. Lowe and M. B. Listrom. *A. H. Horan* 832
- Re: Intermediate-Term Survival Results in Clinically Understaged Prostate Cancer Patients Following Radical Prostatectomy, by W. J. Catalona, D. R. Miller and L. R. Kavoussi. *P. H. Lange* 832
- Re: Is Antibiotic Administration Indicated After Outpatient Cystoscopy, by A. L. Manson. *M. M. Hares* ... 833
- Stone Composition is No Guide to Strength: Changing Direction of Research. *K. T. Ison and M. J. Coptcoat* 833
- Re: Distribution of Patients With 2,8 Dihydroxyadenine Urolithiasis and Adenine Phosphoribosyltransferase Deficiency in Japan, by N. Kamatani, T. Sonoda and K. Nishioka. *M. J. Gleeson and D. P. Griffith* ... 834

INVESTIGATIVE UROLOGY

- This Month in Investigative Urology: Gubernaculum and Testicular Descent. *J. Rajfer* 836
- Growth and Differentiation of Gubernaculum Testis During Testicular Descent in Pig: Changes in Extracellular Matrix, DNA Content, and Hyaluronidase, β -Glucuronidase and β -N-Acetylglucosaminidase Activities. *J. M. Fentener Van Vlissingen, C. A. M. Koch, B. Delpach and C. J. G. Wensing* 837
- Urinary Enzymes and Calcium Oxalate Urolithiasis. *S. R. Khan, P. N. Shevock and R. L. Hackett* 846
- Abnormalities of Responses to Autonomic Stimulation in Mouse Urinary Bladder Associated With Semliki Forest Virus-Induced Demyelination. *H. E. Moss, E. M. Tansey and G. Burnstock* 850
- Qualitative Analysis of Four-Channel, High-Resolution Urethral Pressure Profile of Female Dog. *D. de Haas, P. J. Steinberg and P. J. Kloppe* 855
- Functional and Biochemical Alterations in Rabbit Urinary Bladder Following Ileocystoplasty. *H. S. Gill, A. J. Wein, M. R. Ruggieri, K. E. Whitmore and R. M. Levin* 860
- Response of Rat Urinary Bladder Microcirculation to Photodynamic Therapy. *M. W. R. Reed, D. A. Schuschke, D. M. Ackermann, J. I. Harty, T. J. Wieman and F. N. Miller* 865

Muscarinic Cholinergic Receptors in Normal and Neurogenic Human Bladder. <i>H. Lepor, D. Gup, E. Shapiro and M. Baumann</i>	869
Effect of Tumor Necrosis Factor and Interferon Gamma on Human Renal Carcinoma Cell Line Growth. <i>L. R. Kavoussi, R. A. Ruesing, M. A. Hudson, W. J. Catalona and T. L. Ratliff</i>	875
Two Circulatory Routes Within Human Corpus Cavernosum Penis: Scanning Electron Microscopic Study of Corrosion Casts. <i>Y. Banya, T. Ushiki, H. Takagane, H. Aoki, T. Kubo, T. Ohhori and C. Ide</i>	879
Neuroendocrine Prostate: Characterization and Quantitation of Calcitonin in Human Gland. <i>N. S. Davis, P. A. DiSant'Agnese, J. F. Ewing and R. A. Mooney</i>	884

UROLOGICAL SURVEY

Diagnostic Urology and Testis Cancer	890
Renal Physiology, Renal Failure and Hypertension	893
Kidney Transplantation and Renovascular Hypertension	898
Voiding Function and Dysfunction	905
Penis, Urethra, Trauma and Fistulas	913

News and Announcements	917
-------------------------------------	-----

NUMBER 4, OCTOBER

CLINICAL UROLOGY

Review Article

Manifestations of Advanced Prostate Cancer: Prognosis and Treatment. <i>B. V. Surya and J. A. Provet</i>	921
---	-----

Special Article

Future of Urology. <i>P. C. Peters</i>	929
--	-----

Original Articles

Experience With Extra-Adrenal Pheochromocytoma. <i>D. A. Goldfarb, A. C. Novick, E. L. Bravo, R. A. Straffon, J. E. Montie and R. Kay</i>	931
Cystine Calculi—Rough and Smooth: New Clinical Distinction. <i>K. M. Bhatta, E. L. Prien, Jr. and S. P. Dretler</i>	937
Small Caliceal Stones: What is Best Method of Treatment? <i>N. R. Netto, Jr., J. F. A. Claro, U. Ferreira and G. C. Lemos</i>	941
Detection of Renal Carcinoma Extension Into Renal Vein and Inferior Vena Cava: Prospective Comparison of Venacavography and Magnetic Resonance Imaging. <i>J. J. Horan, C. N. Robertson, P. L. Choyke, J. A. Frank, D. L. Miller, H. I. Pass and W. M. Linehan</i> (Editorial Comment by J. B. deKernion)	943
Flexible, Actively Deflectable Fiberoptic Ureteronephroscopy. <i>L. Kavoussi, R. V. Clayman and J. Basler</i> ..	949
Treatment of Distal Ureteral Stones in Horse Riding Position. <i>K. S. J. W. Ackaert, P. Dik, M. T. W. T. Lock, K. H. Kurth and F. H. Schröder</i>	955
Long-Term Results of Transurethral Lithotripsy With Rigid Ureteroscope: Injury of Intramural Ureter. <i>Y. Ono, S. Ohshima, T. Kinukawa, O. Matsuura, S. Hirabayashi and S. Yamada</i>	958
Nontunneled Ureterocolonic Anastomosis: Alternate to Tunneled Implantation. <i>D. Bejany, G. Suarez, M. Penalver and V. Politano</i>	961
Renal Function and Upper Urinary Tract Configuration Following Urinary Diversion to Continent Ileal Reservoir (Kock Pouch): Prospective 5 to 11-Year Followup After Reservoir Construction. <i>S. Åkerlund, K. Delin, N. G. Kock, G. Lycke, B. M. Philipson and R. Volkmann</i>	964
Experience With Portable Ultrasound Equipment and Measurement of Urine Volumes: Inter-User Reliability and Factors of Patient Position. <i>T. L. Massagli, D. D. Cardenas and E. W. Kelly</i>	969
Computerized Tomography: Unreliable Method for Accurate Staging of Bladder Tumors in Patients Who are Candidates for Radical Cystectomy. <i>G. E. Voges, E. Tauschke, M. Stöckle, P. Alken and R. Hohenfellner</i> ..	972
Percutaneous Bacillus Calmette-Guerin Perfusion of Upper Urinary Tract for Carcinoma In Situ. <i>U. E. Studer, G. Casanova, R. Kraft and E. J. Zingg</i> (Editorial Comments by D. L. Lamm and M. S. Soloway) ..	975
Expression of Blood Group Precursor T Antigen as Prognostic Marker for Human Bladder Cancer Treated by Bacillus Calmette-Guerin and Interleukin-2. <i>J. A. Dow, P. A. di Sant'Agnese and A. T. K. Cockett</i> (Editorial Comments by T. L. Ratliff and D. L. Lamm)	978
Urethral Remnant Tumors Following Simultaneous Partial Urethrectomy and Cystectomy for Bladder Carcinoma. <i>T. Shinka, Y. Uekado, H. Aoshi, T. Komura and T. Ohkawa</i> (Editorial Comment by P. F. Schellhammer)	983
Use of Malleable Penile Prosthesis in Treatment of Erectile Dysfunction: Prospective Study of Postoperative Adjustment. <i>D. J. Krauss, L. J. Lantinga, M. P. Carey, A. W. Meisler and C. M. Kelly</i>	988
Hyperprolactinemia and Impotence: Why, When and How to Investigate. <i>M. P. Leonard, C. J. Nickel and A. Morales</i>	992
Priapism: Avoidable Complication of Pharmacologically Induced Erection. <i>A. Fouda, M. Hassouna, E. Beddoe, D. Kalogeropoulos, Y. M. Binik and M. M. Elhilali</i> (Editorial Comments by C. B. Brendler and T. F. Lue)	995
Prevalence of Carcinoma In Situ and Other Histopathological Abnormalities in Testes of Men With History of Cryptorchidism. <i>A. Giwercman, E. Bruun, C. Frimodt-Møller and N. E. Skakkebaek</i> (Editorial Comments by S. S. Howards and J. Rajfer)	998

Metastatic Cancer to Testes: Report of 20 Cases and Review of Literature. <i>S. R. Patel, R. L. Richardson and L. Kvols</i>	1003
Prostatitis Associated With Chlamydia Trachomatis in 6 Patients. <i>A. W. Bruce and G. Reid</i>	1006
Evaluation of Transrectal Ultrasound in Early Detection of Prostate Cancer. <i>H. B. Carter, U. M. Hamper, S. Sheth, R. C. Sanders, J. I. Epstein and P. C. Walsh</i>	1008
Clinical Use of Prostate Specific Antigen in Patients With Prostate Cancer. <i>M. A. Hudson, R. R. Bahnson and W. J. Catalona</i>	1011
Wheat Bran in Selective Therapy of Absorptive Hypercalciuria: Study Performed on 18 Lithiasic Patients. <i>A. Tizzani, G. Casetta, P. Piana and D. Vercelli</i>	1018
Urologists At Work	
Use of Biopsy Gun for Transcutaneous Testicular Biopsies. <i>J. Rajfer and S. Binder</i>	1021
Prostatic Needle Biopsy: Simple Technique for Increasing Accuracy. <i>S. Marshall</i>	1023
Urological Neurology and Urodynamics	
Doxepin in Treatment of Female Detrusor Overactivity: Randomized Double-Blind Crossover Study. <i>G. Lose, L. Jørgensen and P. Thunedborg</i>	1024
Terodiline: Dose Titrated, Multicenter Study of Treatment of Idiopathic Detrusor Instability in Women. <i>A. Tapp, M. Fall, J. Norgaard, A. Massey, R. Choa, T. Carr, M. Korhonen and P. Abrams</i> (Editorial Comment by A. J. Wein)	1027
Functional Characteristics of Continent Ileocecal Urinary Reservoir: Mechanisms of Urinary Continence. <i>P. R. Carroll, J. C. Presti, Jr., J. W. McAninch and E. A. Tanagho</i>	1032
Transvaginal Urethrolisis After Obstructive Urethral Suspension Procedures. <i>E. J. McGuire, W. Letson and S. Wang</i> (Editorial Comment by S. Raz)	1037
Pediatric Articles	
Relationship of Deoxyribonucleic Acid Content to Conventional Prognostic Factors in Wilms Tumor. <i>L. J. Layfield, A. W. S. Ritchie and R. Ehrlich</i>	1040
Single Vaginal Ectopic Ureter via Gartner's Duct Cyst Spontaneously Perforating into Bladder. <i>K. Watanabe, A. Ogawa, Y. Inoue and T. Yoneyama</i>	1044
Urinary Tract Obstruction Secondary to Presacral Teratoma: Missed Diagnosis. <i>P. S. Malone, P. G. Duffy and P. G. Ransley</i>	1047
Bladder Autoaugmentation: Partial Detrusor Excision to Augment Bladder Without Use of Bowel. <i>P. C. Cartwright and B. W. Snow</i>	1050
Urethral Dilation in Management of Urological Complications of Myelodysplasia. <i>S. C. Wang, E. J. McGuire and D. A. Bloom</i>	1054
Persistent Cloaca and Phallic Urethra. <i>G. Karlin, W. Brock, M. Rich and A. Peña</i>	1056
Partial Transposition of Penis and Scrotum With Anterior Urethral Diverticulum in Child Born With Caudal Regression Syndrome. <i>A. M. Shanberg and M. T. Rosenberg</i>	1060
Intracorporeal Pressure Monitoring During Artificial Penile Erection. <i>J. P. Gearhart and J. L. Mostwin</i> ..	1063
Bilateral Prepubertal Carcinoma In Situ of Testis and Ambiguous External Genitalia. <i>D. Cortes, J. Thorup and N. Graem</i>	1065
Editorial	1070
Case Reports	
Bladder Wall Calcification After Intravesical Mitomycin C Treatment of Superficial Bladder Cancer. <i>P. C. Drago, R. A. Badalament, J. Lucas and J. R. Drago</i> (Editorial Comment by M. S. Soloway)	1071
Systemic Bacillus Calmette-Guerin Infection After Transurethral Administration for Superficial Bladder Carcinoma. <i>G. D. Sakamoto, J. Burden and D. Fisher</i> (Editorial Comment by D. L. Lamm)	1073
Primary Penile Lymphoma in Patient With Peyronie's Disease. <i>G. S. M. Yu, U. O. Nseyo and J. W. Carson</i> ..	1076
Simple Cyst of Testis. <i>R. R. Dmochowski, D. C. Rudy, S. Weitzner and J. N. Corriere, Jr.</i>	1078
Prostate Specific Antigen: Not Detectable Despite Tumor Progression After Radical Prostatectomy. <i>D. E. Goldrath and E. M. Messing</i> (Editorial Comment by P. H. Lange)	1082

INVESTIGATIVE UROLOGY

This Month in Investigative Urology: Vacuum-Induced Erections. <i>I. Sharlip</i>	1086
Effect of Subatmospheric Pressure on Simian Penis. <i>W. Diederichs, N. F. Kaula, T. F. Lue and E. A. Tanagho</i>	1087
Effect of Acoustic Shock Waves on Clonogenic Growth and Drug Sensitivity of Human Tumor Cells In Vitro. <i>M. E. Berens, C. E. Welander, A. S. Griffin and D. L. McCullough</i>	1090
Solubility of Uric Acid and Supersaturation of Monosodium Urate: Why is Uric Acid so Highly Soluble in Urine? <i>H. Iwata, S. Nishio, M. Yokoyama, A. Matsumoto and M. Takeuchi</i>	1095
Characterization of Beta-Adrenergic Receptor Subtypes of Upper and Lower Renal Pelvis in Rabbits. <i>S. Kondo, J. Latifpour, T. Morita and R. M. Weiss</i>	1099
Intravenous Infusion of Irrigating Fluids Containing Glycine or Mannitol With and Without Ethanol. <i>R. G. Hahn, H. P. Stalberg and S. A. Gustafsson</i>	1102
Human Renal Cell Carcinoma in Six Day Subrenal Capsule Assay. <i>M. G. Weissglas, J. C. Romijn, J. W. van Dongen, M. J. Cappendijk, F. J. ten Kate and K. H. Kurth</i>	1106

Plasma Shield Lasertripsy: In Vitro Studies. <i>K. M. Bhatta, D. I. Rosen and S. P. Dretler</i>	1110
Cell Proliferation of Human Bladder Tumors. <i>H. Tsujihashi, H. Matsuda, S. Uejima, T. Akiyama and T. Kurita</i>	1113
Regulation of Adrenergic Activity in Penile Corpus Cavernosum. <i>I. Saenz de Tejada, N. Kim, I. Lagan, R. J. Krane and I. Goldstein</i>	1117
Stimulation of Epithelial Hyperplasia in Rat Urinary Bladder by Escherichia Coli Cystitis. <i>K. Uchida, S. Samma, K. Rinsho, J. R. Warren and R. Oyasu</i>	1122
Effect of Chronic Ischemia on Glucose Metabolism of Rabbit Urinary Bladder. <i>A. T.-L. Lin, F. C. Monson, K. Kato, N. Haugaard, A. J. Wein and R. M. Levin</i>	1127
Effects of Pinacidil and Cromakalim (BRL 34915) on Bladder Function in Rats With Detrusor Instability. <i>A. Malmgren, K.-E. Andersson, C. Sjögren and P. O. Andersson</i>	1134
Urethral Reconstruction Using Carbon Dioxide Laser: Experimental Evaluation. <i>G. S. Ganesan, D. P. Poppas, C. J. Devine, Jr. and S. M. Schlossberg</i>	1139
Investigative Grammar	1142

UROLOGICAL SURVEY

Benign and Malignant Neoplasms of Prostate	1144
Imaging	1146
Pediatric Urology	1153
Perioperative Care	1162
Urinary Tract Infection	1167
Book Review	1170

Information for Authors	1171
-----------------------------------	------

NUMBER 5, NOVEMBER

CLINICAL UROLOGY

Review Article

Assessment of Current Use of Human Interferons in Therapy of Urological Cancers. <i>J. S. Horoszewicz and G. P. Murphy</i>	1173
--	------

Original Articles

Evaluation of Pediatric Cadaver Kidneys Transplanted Into Adult Recipients Receiving Cyclosporine. <i>C. H. Hudnall, E. E. Hodge, A. S. Centeno, J. J. Nicastro-Holzmann, D. Torbet, C. Gomez and L. H. W. Banowsky</i>	1181
Management of Simultaneous Renal and Ureteral Calculi: Combined Extracorporeal Shock Wave Lithotripsy and Ureterscopy Under Single Anesthetic. <i>M. V. Jarowenko, J. A. Belis and T. J. Rohner, Jr.</i>	1186
Evaluation of Extracorporeal Shock Wave Lithotripsy Without Anesthesia Using Dornier HM3 Lithotripter Without Technical Modifications. <i>B. Pettersson, H.-G. Tiselius, A. Andersson and I. Eriksson</i>	1189
Comparative Study of Ileal Conduit, Kock Pouch and Modified Indiana Pouch. <i>T. E. Ahlering, A. C. Weinberg and B. Razor</i>	1193
Kock Pouch and S Bladder: 2 Different Ways of Lower Urinary Tract Reconstruction. <i>F. Schreiter and F. Noll</i>	1197
Nonrefluxing Colonic Conduits: Long-Term Life-Table Analysis. <i>D. A. Husmann, G. A. McLorie and B. M. Churchill</i>	1201
Management of Rectal Injuries During Radical Cystectomy. <i>M. Kozminski, J. W. Konnak and H. B. Grossman</i>	1204
Deoxyribonucleic Acid Flow Cytometry on Primary Adenocarcinoma of Bladder: Analysis of 36 Cases. <i>D. J. Grignon, A. El-Naggar, J. Y. Ro, D. E. Johnson and A. G. Ayala</i>	1206
Neoadjuvant Intra-Arterial Chemotherapy in Treatment of Advanced Transitional Cell Carcinoma of Bladder: Results and Followup. <i>T. P. Galetti, J. E. Pontes, J. Montie, S. VanderBrug Medendorp and R. Bukowski</i> (Editorial Comments by M. Garnick and N. J. Vogelzang)	1211
Urethral False Passage as Complication of Intermittent Catheterization. <i>N. Koleilat, A. A. Sidi and R. Gonzalez</i>	1216
Papillary Prostatic Epithelial Hyperplasia of Urethra: Cause of Hematuria in Young Men. <i>S. K. Sogbein and A. A. Steele</i>	1218
Treatment of Benign Urethral Strictures Using Sapphire Tipped Neodymium:YAG Laser. <i>J. A. Smith, Jr.</i>	1221
Mesh Graft Urethroplasty Using Split Thickness Skin Graft or Foreskin. <i>F. Schreiter and F. Noll</i> (Editorial Comments by J. M. Pierce and C. J. Devine, Jr.)	1223
Continence Following Nerve-Sparing Radical Prostatectomy. <i>P. D. O'Donnell and B. F. Finan</i> (Editorial Comment by A. J. Wein)	1227
Factors Predicting Outcome of Varicocele Repair for Subfertility: Value of Luteinizing Hormone-Releasing Hormone Test. <i>A. Bickel and G. Dickstein</i> (Editorial Comment by L. I. Lipshultz and H. Fisch)	1230
Evidence for Testicular Impairment After Long-Term Treatment With Luteinizing Hormone-Releasing Hormone Agonist in Elderly Men. <i>A. U. Decensi, D. Guarneri, P. Marroni, L. Di Cristina, M. Paganuzzi and F. Boccardo</i> (Editorial Comment by J. L. Gabrilove)	1235

Histology of Tumor Residuals Following Chemotherapy in Patients With Advanced Nonseminomatous Testicular Cancer. <i>S. D. Fosså, N. Aass, S. Ous, J. Høie, A. E. Stenwig, H. H. Lien, E. Paus and O. Kaalhus</i> (Editorial Comments by J. P. Richie and J. P. Donohue)	1239
Has Ultrasound Influenced Therapy Concept of Blunt Scrotal Trauma? <i>Ch. Kratzik, A. Hainz, W. Kuber, G. Donner, G. Lunglmayr, J. Frick and H. J. Schmoller</i>	1243
Transurethral Enucleation of Benign Prostatic Hyperplasia. <i>Y. Hiraoka and M. Akimoto</i>	1247
Symptom Analysis and Uroflowmetry 7 Years After Transurethral Resection of Prostate. <i>K. T. Nielsen, M. M. Christensen, P. O. Madsen and R. C. Bruskewitz</i>	1251
Comparison of Nuclear Morphometry and Gleason Grade as Predictor of Prognosis in Stage A2 Prostate Cancer: Critical Analysis. <i>A. W. Partin, A. C. Walsh, R. V. Pitcock, J. L. Mohler, J. I. Epstein and D. S. Coffey</i>	1254
Sonographic and Pathological Staging of Patients With Clinically Localized Prostate Cancer. <i>G. L. Andriole, D. E. Coplen, D. J. Mikkelsen and W. J. Catalona</i>	1259
Pattern of Failure After Radical Retropubic Prostatectomy for Clinically and Pathologically Localized Adenocarcinoma of Prostate: Influence of Tumor Deoxyribonucleic Acid Ploidy. <i>M. L. Blute, O. Nativ, H. Zincke, G. M. Farrow, T. Therneau and M. M. Lieber</i>	1262
Results of Local and/or Systemic Adjuvant Therapy in Management of Pathological Stage C or D1 Prostate Cancer Following Radical Prostatectomy. <i>G. E. Carter, G. Lieskovsky, D. G. Skinner and Z. Petrovich</i> (Editorial Comment by D. F. Paulson)	1266
Magnesium-to-Calcium Ratio in Tap Water, and Its Relationship to Geological Features and Incidence of Calcium-Containing Urinary Stones. <i>K. Kohri, M. Kodama, Y. Ishikawa, Y. Katayama, M. Takada, Y. Katoh, K. Kataoka, M. Iguchi and T. Kurita</i>	1272
Effective Prophylaxis of Recurrent Urinary Tract Infections in Premenopausal Women by Postcoital Administration of Cephalexin. <i>A. Pfau and T. G. Sacks</i>	1276

Urologists At Work

Construction of Intestinal Stoma With Intraluminal Stapling Device. <i>J. F. Donovan, H. N. Winfield and R. D. Williams</i>	1279
Improving Exposure of Prostate in Radical Retropubic Prostatectomy: Longitudinal Bunching of Deep Venous Plexus. <i>R. P. Myers</i>	1282

Pediatric Articles

Ureterocalicostomy: Indications and Results in 21 Patients. <i>H.-G. J. Mesrobian and P. P. Kelalis</i>	1285
Pyeloureterostomy With Appendiceal Interposition. <i>H.-G. J. Mesrobian and R. G. Azizkhan</i>	1288
Indomethacin Suppository to Treat Primary Nocturnal Enuresis: Double-Blind Study. <i>N. S. D. Al-Waili</i> (Editorial Comment by A. J. Wein)	1290
Megacyst of Penis. <i>I. M. Viljoen and C. A. Beukes</i>	1293
Torsion of Cavernous Lymphangioma: Unusual Cause of Acute Scrotum. <i>E. O. Abara, B. M. Churchill, V. Edwards and M. J. Phillips</i>	1296
Ambiguous Genitalia, Gonadoblastoma, Aniridia and Mental Retardation With Deletion of Chromosome 11. <i>J. Martinez-Mora, L. Audi, N. Toran, R. Isnard, A. Castellvi, M. Perez Iribarne and J. Egozcue</i>	1298

Editorials

Urinary Diversion. <i>C. A. Olsson</i>	1301
New Staging Systems for Prostate Cancer. <i>W. J. Catalona and W. F. Whitmore, Jr.</i>	1302

Case Reports

Multiple Unilateral Renal Angiomyolipomas With Regional Lymphangioliomyomatosis. <i>G. S. McIntosh, S. H. Dutoit, N. V. Chronos and A. V. Kaisary</i>	1305
Angiomyolipoma of Spermatic Cord: Case Report and Literature Review. <i>T. A. Castillenti and A. P. Bertin</i>	1308
Ureterocutaneous Fistula: Case Report of Treatment by Subtrigonal Injection of Polytetrafluoroethylene (Sting Procedure). <i>M. Saslawsky, C. Niederberger, M. Schacht, L. Prinz and L. Ross</i>	1310
Adenocarcinoma of Prostate Metastatic to Ureter With Associated Ureteral Stone. <i>C. A. Hulse and T. K. O'Neill</i>	1312
Unique Urinary-Fecal Calculus After Cystectomy and Ureterosigmoidostomy. <i>W. E. Goodwin, J. J. Kaufman and R. K. Tompkins</i>	1314
Bladder Perforation Secondary to Clean Intermittent Catheterization. <i>E. M. Reisman and G. M. Preminger</i>	1316
Bladder Lymphoma: Diagnosis and Documentation of Response by Magnetic Resonance Imaging. <i>A. J. Johnson, C. M. Dixon and W. Negendank</i>	1318
Adult Rhabdomyosarcoma of Bladder, Complete Response to Radiation Therapy. <i>R. E. Taylor and A. Busuttil</i>	1321
Heterotopic Bone Formation in Corpus Cavernosum: Complication of Papaverine-Induced Priapism. <i>J. Vapnek and T. F. Lue</i> (Editorial Comment by C. C. Carson, III)	1323
Clinically Occult Leydig Cell Tumor Presenting With Gynecomastia. <i>G. P. Haas, S. Pittaluga, L. Gomella, W. D. Travis, R. J. Sherins, J. L. Doppman, W. M. Linehan and C. Robertson</i>	1325
Prostate Cancer With Solitary Parotid Metastasis Correctly Diagnosed With Immunohistochemical Stains. <i>J. W. Moul, D. F. Paulson, G. Fuller, M. R. Gottfried and W. L. Floyd</i>	1328
Urogenital Sinus-Ejaculatory Duct Cyst: Case Report With Proposed Clinical Classification and Review of Literature. <i>J. S. Mayersak</i>	1330

Letters to the Editor

Re: Importance of Marker Chromosomes in Superficial Transitional Cell Carcinoma of Bladder: 50 Patients Followed Up to 17 Years, by W. H. Falor and R. M. Ward-Skinner. <i>E. Kleer, I. J. Powell and M. Tyrkus</i>	1333
Re: Continent Ileal Bladder for Urinary Tract Reconstruction After Cystectomy: Survey of 44 Patients, by H. Melchior, C. Spehr, I. Knop-Wagemann, M. C. Persson and K. P. Juenemann. <i>J. L. Weingarten and W. J. Cromie</i>	1333
Re: Rectal Perforation as Complication of Urethral Instrumentation: 2 Case Reports, by G. C. McDowell, II and H. A. Wise, II. <i>L. Kavoussi, D. Mikkelsen and R. Clayman</i>	1333
Re: Significance of Prior Anti-Incontinence Surgery in Women Who Present With Urinary Incontinence, by S. A. Awad, H. D. Flood and K. L. Acker. <i>G. Frankel</i>	1334
Re: Vaginal Wall Sling, by S. Raz, A. L. Siegel, J. L. Short and J. A. Snyder. <i>R. F. Gittes</i>	1335
Re: Late Hematogenous Infection of Penile Prostheses, by C. C. Carson and C. N. Robertson. <i>A. J. Drinnan and C. M. Gogan</i>	1335
Absent Cross-Circulation Between Corpora Cavernosa. <i>E. J. Keogh</i>	1335
Re: Combination of Cypoterone Acetate and Low Dose Diethylstilbestrol in Treatment of Advanced Prostatic Carcinoma, by S. L. Goldenberg, N. Bruchovsky, P. S. Rennie and C. M. Coppin. <i>E. Varenhorst and L. Wallentin</i>	1335

INVESTIGATIVE UROLOGY

Prediction of Metastatic Potential in Animal Model of Prostate Cancer: Flow Cytometric Quantification of Cell Surface Charge. <i>H. B. Carter, A. W. Partin and D. S. Coffey</i>	1338
Monoclonal Antibody KI-67 Defined Growth Fraction in Benign Prostatic Hyperplasia and Prostatic Cancer. <i>M. P. W. Gallee, E. Visser-de Jong, F. J. W. ten Kate, F. H. Schroeder and Th. T. van der Kwast</i>	1342
Morphology of Mineral Deposits on Encrusted Urinary Catheters Investigated by Scanning Electron Microscopy. <i>A. J. Cox and D. W. L. Hukins</i>	1347
Treatment System for Whole Bladder Wall Photodynamic Therapy With In Vivo Monitoring and Control of Light Dose Rate and Dose. <i>J. P. A. Marynissen, H. Jansen and W. M. Star</i>	1351
Rapid Screening of Potential Human Bladder Carcinogens: Genotoxicity in Meiosis Repair Deficient Drosophila Melanogaster. <i>L. M. Lamm, D. F. Reichert and D. L. Lamm</i>	1356
Urothelial Injury From Ethylenediaminetetraacetic Acid Used as Irrigant in Urinary Tract. <i>M. H. Kane, J. S. Rodman, B. Horten, J. Reckler, D. Marion and E. D. Vaughan, Jr.</i>	1359
Bladder Neck Suspension Material Investigated in Rabbit Model. <i>R. C. Bruskewitz, K. T. Nielsen, P. H. Graversen, W. D. Saville and T. C. Gasser</i>	1361
Epidermal Growth Factor Receptor Gene Expression in Normal Human Kidney and Renal Cell Carcinoma. <i>E. R. Sargent, L. G. Gomella, A. Belldegrun, W. M. Linehan and A. Kasid</i>	1364
Alpha-Adrenoceptor Function in Isolated Penile Circumflex Veins From Potent and Impotent Men. <i>H. J. Kirkeby, A. Forman, S. Sørensen and K.-E. Andersson</i>	1369
Effects of Experimental Varicocele Require Neither Adrenal Contribution Nor Venous Reflux. <i>T. T. Turner and T. J. Lopez</i>	1372
Combination Immunotherapy of Murine Transitional Cell Cancer Using BCG and Interferon-Inducing Pyrimidinone. <i>M. F. Sarosdy and C. A. Kierum</i>	1376
Investigative Grammar	1380

UROLOGICAL SURVEY

Principles of Oncology and Immunology, and Tumors of Bladder, Penis and Urethra	1382
Male Infertility	1389
Sexual Function and Dysfunction	1391
Renal Calculi	1393
Renal Tumors, Retroperitoneum, Ureter, and Urinary Diversion and Reconstruction	1397

News and Announcements	1400
-------------------------------	------

NUMBER 6, DECEMBER

CLINICAL UROLOGY**Review Article**

Venous Thromboembolism. <i>D. W. Brenner, M. A. Fogle and P. F. Schellhammer</i>	1403
--	------

Original Articles

Initial EDAP LT-01 Lithotripsy Group Experience in United States. <i>H. C. Miller, L. A. Collins, A. M. Turbow, B. A. Turbow, M. E. Beall, R. M. Berger, J. M. Lebowitz, I. S. Young, R. I. Kahn, J. B. Karol, E. J. Collins and P. R. Getson</i>	1412
Extracorporeal Shock Wave Lithotripsy as Monotherapy of Staghorn Renal Calculi: 3 Years of Experience. <i>C. Constantinides, F. Recker, P. Jaeger and D. Hauri</i>	1415
Abdominal Radiograph and Renal Ultrasound Versus Excretory Urography in Evaluation of Asymptomatic Patients After Extracorporeal Shock Wave Lithotripsy. <i>B. F. Coughlin, B. Risius, S. B. Stroom, R. J. Lorig and S. W. Siegel</i> (Editorial Comments by P. Abbitt and H. M. Pollack)	1419

Lessons Learned in Patients With Large Steinstrasse. <i>J. L. Weinerth, J. A. Flatt and C. C. Carson, III</i> . . .	1425
Use of Indomethacin Suppositories in Prophylaxis of Recurrent Ureteral Colic. <i>D. A. Kapoor, S. Weitzel, J. J. Mowad, S. Melanson and J. Gillen</i> . . .	1428
Modified Benckroun Technique for Continent Ileal Stoma. <i>J. M. Guzman, L. M. de Oca, R. Gonzalez and C. J. Ercole</i> . . .	1431
Retroperitoneal Neural Sheath Tumors: Cleveland Clinic Experience. <i>B. V. Guz, D. P. Wood, Jr., J. E. Montie and J. E. Pontes</i> . . .	1434
Choice of Optimal Diluent for Intravesical Bacillus Calmette-Guerin Administration. <i>M. A. Hudson, W. J. Catalona, J. K. Ritchey, J. Aslanzadeh, E. J. Brown and T. L. Ratliff</i> . . .	1438
Comparative Flow Cytometric Deoxyribonucleic Acid Studies on Exophytic Tumor and Random Mucosal Biopsies in Untreated Carcinoma of Bladder. <i>U. Norming, C. R. Nyman and B. Tribukait</i> . . .	1442
Radical Radiotherapy for Muscle Invasive Transitional Cell Carcinoma of Bladder: Failure Analysis. <i>M. K. Gospodarowicz, N. V. Hawkins, G. A. Rawlings, J. G. Connolly, M. A. S. Jewett, G. M. Thomas, J. G. Herman, P. G. Garrett, T. Chua, W. Duncan, M. Buckspan, L. Sugar and W. D. Rider</i> (Editorial Comments by W. U. Shipley, M. A. Bagshaw and W. F. Whitmore, Jr.) . . .	1448
Scrotal Island Flap Urethroplasty in Management of Bulbar Urethral Strictures. <i>J. A. Provet, B. V. Surya, I. Grunberger, K.-E. Johanson and J. Brown</i> (Editorial Comments by G. D. Webster and W. Brannan) . . .	1455
Mayo Clinic Experience With Use of AMS800 Artificial Urinary Sphincter for Urinary Incontinence Following Radical Prostatectomy. <i>J. C. Gundian, D. M. Barrett and B. G. Parulkar</i> . . .	1459
Correlation of Altered Penile Ultrastructure With Clinical Arterial Evaluation. <i>C. Persson, W. Diederichs, T. F. Lue, T.-S. B. Yen, I. J. Fishman, P. H. McLin and E. A. Tanagho</i> . . .	1462
Evaluation of Vasculogenic Erectile Impotence Using Penile Duplex Ultrasonography. <i>R. Shabsigh, I. J. Fishman, E. T. Quesada, C. K. Seale-Hawkins and J. K. Dunn</i> . . .	1469
Kaposi's Sarcoma of Penis in Patients With Acquired Immunodeficiency Syndrome. <i>F. C. Lowe, D. G. Lattimer and C. E. Metroka</i> . . .	1475
Role of Ilioinguinal Lymphadenectomy and Significance of Histological Differentiation in Treatment of Carcinoma of Penis. <i>E. E. Fraley, G. Zhang, C. Manivel and G. A. Niehans</i> (Editorial Comments by J. P. Richie and J. P. Donohue) . . .	1478
Predictors of Success in Electroejaculation of Spinal Cord Injured Men. <i>D. A. Ohl, C. J. Bennett, M. McCabe, A. C. Menge and E. J. McGuire</i> . . .	1483
Psychological Aspects of Testis Cancer Therapy: Prospective Study. <i>M. Tamburini, A. Filiberti, A. Barbieri, F. Zanoni, G. Pizzocaro, L. Barletta and V. Ventafridda</i> (Editorial Comments by J. P. Richie and J. P. Donohue) . . .	1487
Complications of Therapy for Testicular Cancer. <i>J. W. Moul, J. E. Robertson, S. L. George, D. F. Paulson and P. J. Walther</i> (Editorial Comment by M. B. Garnick) . . .	1491
Vena Caval Resection in Bulky Metastatic Germ Cell Tumors. <i>T. E. Ahlering and D. G. Skinner</i> . . .	1497
Phenol Sclerotherapy for Hydrocele: Study in 55 Patients. <i>M. Savion, Y. Wolloch and A. Savir</i> . . .	1500
Scrotal Graft Technique for Repair of Prostatic-Cutaneous Fistulas. <i>E. J. McGuire, M. Kozminski and S. C. Wang</i> . . .	1502
Spiral Urethral Prosthesis as Alternative to Surgery in High Risk Patients With Benign Prostatic Hyperplasia: Prospective Study. <i>J. Vicente, J. Salvador and G. Chéchéle</i> . . .	1504
Transurethral Incision of Prostate: Preoperative and Postoperative Analysis of Symptoms and Urodynamic Findings. <i>M. J. Kelly, D. Roskamp and G. E. Leach</i> . . .	1507
Prostatic Intraepithelial Neoplasia: Lesion That May be Confused With Cancer on Prostatic Ultrasound. <i>M. K. Brawer, M. A. Rennels, R. B. Nagle, M. H. Soiderer and F. Lee</i> (Editorial Comment by J. Garnett) . . .	1510
Urinary Tract Stone Disease in United States Veteran Population. I. Geographical Frequency of Occurrence. <i>N. S. Mandel and G. S. Mandel</i> . . .	1513
Urinary Tract Stone Disease in United States Veteran Population. II. Geographical Analysis of Variations in Composition. <i>N. S. Mandel and G. S. Mandel</i> . . .	1516
Effect of Captopril on Urinary Cystine Excretion in Homozygous Cystinuria. <i>S. B. Streem and P. Hall</i> (Editorial Comment by G. M. Preminger) . . .	1522

Urologists At Work

Spiral Gonadal Vein Graft Extension of Right Renal Vein in Living Renal Transplantation. <i>D. D. Nghiem</i> . .	1525
Ureteral Irrigation During Ureteroscopy: Rapid Infusion System. <i>J. Rivera and R. J. Canto</i> . . .	1526
Technique of Pudendal Nerve Localization for Block or Stimulation. <i>R. A. Schmidt</i> . . .	1528
Use of Flexible Ureteroscope in Stamey Urethropexy. <i>K. R. Loughlin</i> . . .	1532
Pericatheter Retrograde Urethrography: Introduction of New Device and Technique. <i>L. D. Knoll, W. L. Furlow and W. Karsburg</i> . . .	1533
Prepubic Urethrectomy. <i>H. Van Poppel, E. Strobbe and L. Baert</i> . . .	1536
Simple Technique for Removal of Eroded Penile Prostheses. <i>J. E. Oesterling</i> . . .	1538
New Sterilizing Apparatus for Flexible Cystoscope. <i>B. Houtman</i> . . .	1540

Pediatric Articles

Outcome of Renal Transplantation in Children With Prune Belly Syndrome. <i>Y. Reinberg, J. C. Manivel, D. Fryd, J. S. Najarian and R. Gonzalez</i> . . .	1541
Neonatal Bladder Rupture: Complication of Umbilical Artery Catheterization. <i>D. A. Diamond and C. Ford</i> . .	1543
Nephrogenic Adenoma of Bladder in Children. <i>S. R. Nold, W. J. Terry, F. R. Cerniglia, Jr., E. P. Hawkins, D. R. Roth and E. T. Gonzales, Jr.</i> . . .	1545

Repair of Hypospadias Using Bladder Mucosal Graft in 76 Cases. <i>P. Mollard, P. Mouriquand, G. Bringeon and P. Bugmann</i> (Editorial Comment by C. J. Devine, Jr.)	1548
Hinging Urethral Plate in Hypospadias Meatoplasty. <i>M. A. Rich, M. A. Keating, H. McC. Snyder and J. W. Duckett</i>	1551
Painless Hematuria and Urethral Discharge Secondary to Ectopic Prostate. <i>L. Congleton, W. B. Thomason, D. T. McMullan and G. F. Worsham</i>	1554

Case Reports

Hypertension and Renal Artery Aneurysm: Spontaneous Cure. <i>R. Lauzurica, M. Borrás, J. Bonet, J. Montanya and A. Caralps</i>	1556
Benign Fibrous Histiocytoma of Kidney. <i>N. Sakakibara, T. Seki, A. Maru and T. Koyanagi</i>	1558
Juxtaglomerular Cell Tumor With Elevation of Serum Erythropoietin. <i>L. C. Remyne, F. P. Begun, S. C. Jacobs and R. K. Lawson</i>	1560
Real-Time, Multiplanar Computerized Tomography: New Diagnostic Modality Used in Detection and Endoscopic Removal of Distal Ureteral Fibroepithelial Polyp and Adjacent Calculus. <i>J. E. Oesterling, H. Y. A. Liu and E. K. Fishman</i>	1563
Construction of Antirefluxing Urinary Conduit Using Plicated Ileocecal Segment. <i>R. Bihrlé, C. G. Brito, M. C. Adams, P. W. Woodbury and R. S. Foster</i>	1567
Colchicine Therapy in Primary Amyloidosis of Bladder. <i>R. R. Livingstone, L. A. Sarembock, R. D. Barnes and P. I. Folb</i>	1570
Spermatozoa-Containing Simple Cysts of Rete Testis. <i>B. R. Yalowitz, J. N. Eble and D. C. Wilks</i>	1572
Discordant Human Chorionic Gonadotropin Results Giving Rise to Inappropriate Therapy in Case of Testicular Cancer. <i>K. N. Bulger, P. J. Heskeith and R. K. Babayan</i>	1574
Acute Retention of Urine and Hypogonadism in Man. <i>R. Cox, B. M. Stephenson and D. F. R. Griffiths</i>	1576

INVESTIGATIVE UROLOGY

Detection of Malignant Cells in Voided Urine From Patients With Bladder Cancer, Novel Monoclonal Assay. <i>K. Z. Walker, P. J. Russell, E. A. Kingsley, J. Philips and D. Raghavan</i>	1578
Biodistribution and Radioimmunosciintigraphy Studies of Renal Cell Carcinoma Using Tumor-Preferential Monoclonal Antibodies of F(ab') ₂ Fragments. <i>R. K. Chiou</i>	1584
Inhibition of Implantation of Murine Bladder Tumor by Thiotepa in Cauterized Bladder. <i>J. S. Pan, H. K. Slocum, Y. M. Rustum, W. R. Greco, J. F. Gaeta and R. P. Huben</i>	1589
Combined Therapeutic Effects of Conventional Agents and Immunomodulator, PSK, on Rat Prostatic Adenocarcinoma. <i>D. D. Mickey, L. Carvalho and K. Foulkes</i>	1594
Sequential Flow Cytometry and Single Gene Analysis by Enzymatic Amplification and Allele Specific Oligonucleotide Hybridization of Urothelial Cells. <i>F. J. Meyers, P. H. Gumerlock, R. L. Teplitz, S. L. S. Hatcher and R. W. deVere White</i>	1599
Experimental Obstructive Hydronephrosis in Newborn Rats. XI. One-Year Follow-Up Study of Renal Function and Morphology. <i>G. Claesson, L. Svensson, B. Robertson, S. Josephson and T. Cederlund</i>	1602
Bladder Function in Rats With Short- and Long-Term Diabetes; Effects of Age and Muscarinic Blockade. <i>A. Malmgren, P. O. Andersson and B. Uvelius</i>	1608
Genitourinary Spheroidal Membrane: Experimental Study of New Percutaneously Inserted Prosthetic Device for Control of Urinary Incontinence. <i>D. M. Barrett, B. G. Parulkar and A. A. Malizia, Jr.</i>	1615
Renal Microradiography of Experimental Ureteral Obstruction in Rabbit. <i>R. Gade, D. A. Feinfeld and M. F. Gade</i>	1619
Induction of Metachromasia in Experimentally Induced Hyperplastic/Hypertrophic Changes in Prostate of Cynomolgus Monkey (<i>Macaca Fascicularis</i>). <i>U.-F. Habenicht, M. F. El Etreby, R. Lewis, G. Ghoniem and J. Roberts</i>	1624

UROLOGICAL SURVEY

Subject Index to Abstracts in Volume 142	1628
Diagnostic Urology and Testis Cancer	1636
Renal Physiology, Renal Failure and Hypertension	1639
Kidney Transplantation and Renovascular Hypertension	1644
Voiding Function and Dysfunction	1648
Penis, Urethra, Trauma and Fistulas	1654
Book Review	1658
Information for Authors	1659

Volume Index and Contents

Index, Volume 142	1660
Table of Contents, Volume 142	iii

LOCAL AND SYSTEMIC EFFECTS OF CHRONIC INTRACAVERNOUS INJECTION OF PAPAVERINE, PROSTAGLANDIN E₁, AND SALINE IN PRIMATES

SHERIF R. ABOSEIF, JAN BREZA, RUUD J. L. H. BOSCH, FRANCOIS BENARD,
CHRISTIAN G. STIEF, WALTER STACKL, TOM F. LUE AND EMIL A. TANAGHO*

From the Department of Urology, University of California School of Medicine, San Francisco, California

ABSTRACT

To compare the local and systemic effects of chronic intracavernous injection of papaverine, prostaglandin E₁, and saline on erectile tissue, eight pigtail monkeys underwent 75 injections over a nine-month period. Monkeys were divided into three groups; each group received papaverine (10 mg.), prostaglandin E₁ (20 µg.), or saline (one ml.). The erectile response was closely observed for two hours after each injection to monitor the onset, degree, and duration of erection. Liver function tests were performed every three months to detect early systemic metabolic changes. After sacrifice, the simian penises were perfused in situ and examined histologically with both light and electron microscopy.

Papaverine resulted in an initially strong erectile response, but this was maintained throughout the length of the study in only two monkeys. In contrast, prostaglandin E₁ resulted in tumescence that was maintained in all monkeys over the nine-month period. In addition, the papaverine group had elevated liver enzymes and significant histologic changes with loss of normal architecture on both light and electron microscopy. The other two groups showed only minimal histologic changes or none. (*J. Urol.*, 142: 403-408, 1989)

During the past four years, the intracavernous injection of various vasoactive agents has attracted the attention of many investigators and opened a new avenue for both the diagnosis and management of erectile dysfunction.

The ability of vasoactive substances to induce erection was first reported in 1982 by Virag,¹ when the accidental intracavernous injection of papaverine during a shunting procedure produced erection. Since then, several clinical and laboratory studies have reported the same effect with intracavernous injection of other substances, including phenoxybenzamine,² vasoactive intestinal polypeptide,³⁻⁶ and a calcium channel blocker (Wagner, G.: personal communication). However, at this time papaverine, either alone or in combination with the alpha-1 blocker phentolamine,^{7,8} has assumed primary importance and has been successfully used not only for treatment but also for the diagnosis of erectile dysfunction.⁹⁻¹¹

Despite the effectiveness of these agents, serious local and systemic side effects have been reported: priapism,^{11,12} fibrosis,¹³ dizziness, hypotension, and even one death.¹⁴

Prostaglandin E₁ (PGE₁) is a potent smooth-muscle relaxant that occurs naturally in body fluids and has been found in high concentrations in seminal fluid.¹⁵ Hedlund and Andersson¹⁶ have reported its ability to induce relaxation of isolated human penile erectile tissue and cavernous arteries. Moreover, intracavernous injection of PGE₁ has been proven safe and effective in both European^{17,18} and Japanese¹⁹ clinical trials. The fact that PGE₁ is probably metabolized by penile tissue and is less acidic than papaverine (pH = 5.0 vs. 3.1) would at least theoretically suggest that it would result in fewer complications than those commonly seen with papaverine and alpha-1 blockers.

To identify the most effective substance with the fewest side effects, we undertook this study to compare the effects of

repeated intracavernous injection of papaverine, PGE₁ and saline on erectile tissue in monkeys.

MATERIALS AND METHODS

Eight adult pigtail monkeys, weighing 4.8 to 5.2 kg., were divided into three groups for intracavernous injections: Group 1 (three monkeys) received 10 mg. papaverine (papaverine hydrochloride; Lilly); Group 2 (three monkeys) received 20 µg. PGE₁ (Prostin VR Pediatric; Upjohn); and Group 3 (two monkeys) received normal physiologic saline (one ml.). All monkeys were given a total of 75 injections.

For each injection, the animals were sedated with ketamine hydrochloride (40 mg./kg. body weight) intramuscularly, repeated when necessary to ensure adequate sedation with spontaneous respiration. A rubber band was placed tightly around the base of the penis and the penile skin was properly cleansed with an antiseptic solution. The agent was injected with a 27-gauge needle on the lateral aspect of the mid-portion of the slightly stretched penis proximal to the attachment of the foreskin to avoid subcutaneous hematoma. All injections were limited to one side only. After the drug was delivered, the needle was removed and the puncture site was compressed manually between two fingers. Manual compression and rubberband constriction were maintained for one minute to ensure adequate distribution of the drug into the cavernous tissue and prevent hematoma formation.

The erectile response was closely observed for two hours to monitor the onset, degree and duration of tumescence. To elucidate the erectile response, a subjective grading scale was used: full erection; tumescence; weak response; and no response (full erection = penile angle of 90°, with rigidity; tumescence = maximal increase in length and girth, but no rigidity; weak response = slight increase in length and girth only).

Injections were given twice a week until a total of 75 injections was reached. Liver function tests (SGOT, SGPT) were performed at the beginning of the study and every three months thereafter to detect early systemic metabolic changes.

Accepted for publication February 6, 1989.

* Requests for reprints: Dept. of Urology, Room U-518, University of California, San Francisco, CA 94143.

All animals were sacrificed after 75 injections. The penises were perfused in situ with Bolar's fixative (three per cent glutaraldehyde, two per cent paraformaldehyde in sodium cacodylate buffer) and the cavernous tissue was stained with hematoxylin and eosin and trichrome stain for light microscopy and uranyl acetate-lead citrate for electron microscopy.

For better localization of pathologic changes, the penises were divided into three segments: proximal to the site of injection; the site of the injection; and distal to the site of injection. Each segment was further subdivided into three sections, each about 0.5 cm. thick. As a control, penile tissue samples from two monkeys of the same species that had not undergone injection were prepared in the same fashion for histologic studies.

RESULTS

Erectile response to intracavernous injection. Both papaverine and PGE₁ resulted in a good erectile response initially. However, with repeated injections the responses and complications varied between the two groups (table 1).

Papaverine group. At the beginning of the study, the three monkeys in this group showed an excellent erectile response, full erection that lasted for 30 to 40 min. None of the animals developed priapism with this 10-mg. dose. The strength and the duration of the response were maintained for about 30 injections in two monkeys and for only 22 injections in the third. In the first two, although the degree of erection remained the same, the duration decreased slightly to 20 to 25 min. until injection no. 67 in the first and no. 52 in the second, when it decreased to 10 min. in both and continued of this duration until the end of the study. Slight penile curvature and induration were noted, as was difficulty with injection. In the third monkey, cavernositis developed after 22 injections, but resolved with antibiotic therapy for one week. The animal continued to respond to injection, but the strength and duration of the erectile response gradually decreased until it was completely lost after 52 injections. Towards the end of the study, the penis appeared retracted and fibrotic, and there was marked difficulty in skin puncture and drug delivery.

Prostaglandin E₁ group. Intracavernous injection of PGE₁ resulted in tumescence in all animals, which lasted for about 10 to 15 min. This response was essentially maintained throughout the study. One monkey in this group (No. 5) died of anaphylactic shock in response to ketamine after 61 injections. None of the animals showed any clinical evidence of fibrosis.

Saline group. The intracavernous injection of physiologic saline elicited no erectile response throughout the study.

Liver function studies. Two monkeys in the papaverine group showed an elevation in SGPT (152 IU in one, 98 IU in the second; normal = 35–55 IU) after about 60 injections, which persisted until the end of the study. The other six monkeys

showed no changes. Liver biopsy in these two animals, as well as in the others, showed no significant pathologic changes.

Histologic examination: light microscopy. The monkey penis, similar to the human penis, consists of two corpora cavernosa separated by an incomplete septum, which is deficient distally. Each cavernous body consists of numerous endothelium-lined sinusoidal spaces separated by connective tissue trabeculae containing bundles of smooth muscle cells, nerve fibers and arterioles (fig. 1).

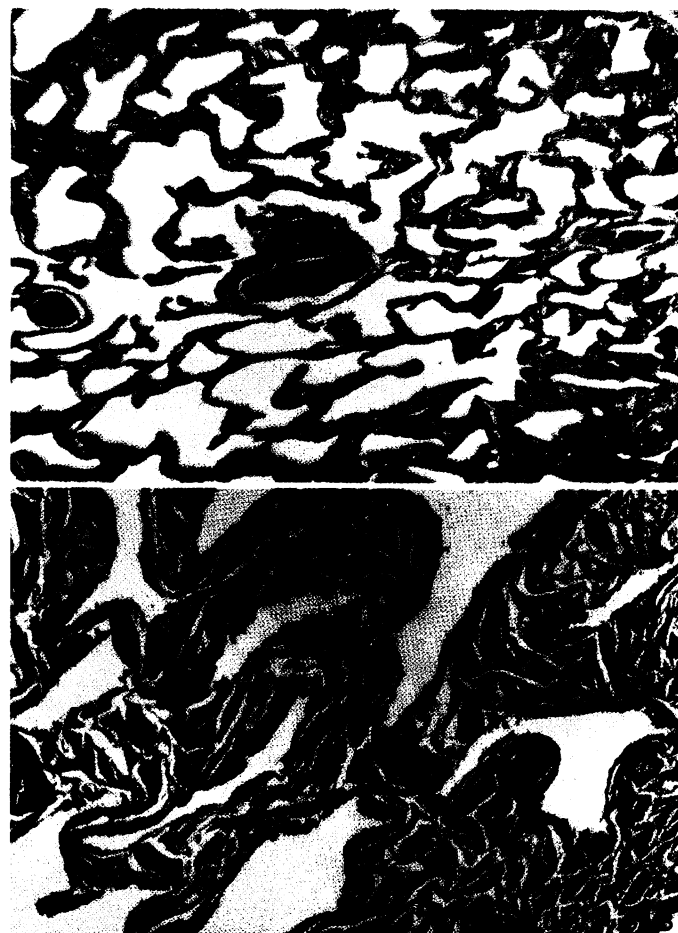

FIG. 1. A, under light microscopy, complete section of cavernous tissue from control specimen shows endothelium-lined sinusoidal spaces separated by connective tissue trabeculae (trichrome stain, magnification $\times 20$). B, control specimen under greater magnification ($\times 85$).

FIG. 2. Cavernous tissue from saline-treated group shows localized area of fibrosis at site of injection (trichrome stain, $\times 20$).

TABLE 1. Erectile response to 75 intracavernous injections of papaverine, PGE₁ and saline in monkeys

Group	Erectile Response			
	Full Erection	Tumescence	Weak Response	No Response
No. 1	60	13	2	0
No. 2	64	8	3	0
No. 3	24	4	24	23
Prostaglandin E ₁				
No. 4	3	68	0	4
No. 5	6	51	0	4
No. 6	4	69	0	2
Saline				
No. 7	—	—	—	75
No. 8	—	—	—	75

In the saline-treated group, the architecture of the cavernous tissue in the proximal and distal segments was well preserved and appeared similar to the control tissue samples. However, in two sections in the middle segment (at the site of the injection), there was a localized area of mild fibrosis and degeneration of the smooth muscles (fig. 2).

Samples from all three monkeys in the papaverine group showed significant histologic changes with loss of normal architecture, both at the site of the injection and in the proximal and distal segments. A variety of pathologic changes were seen:

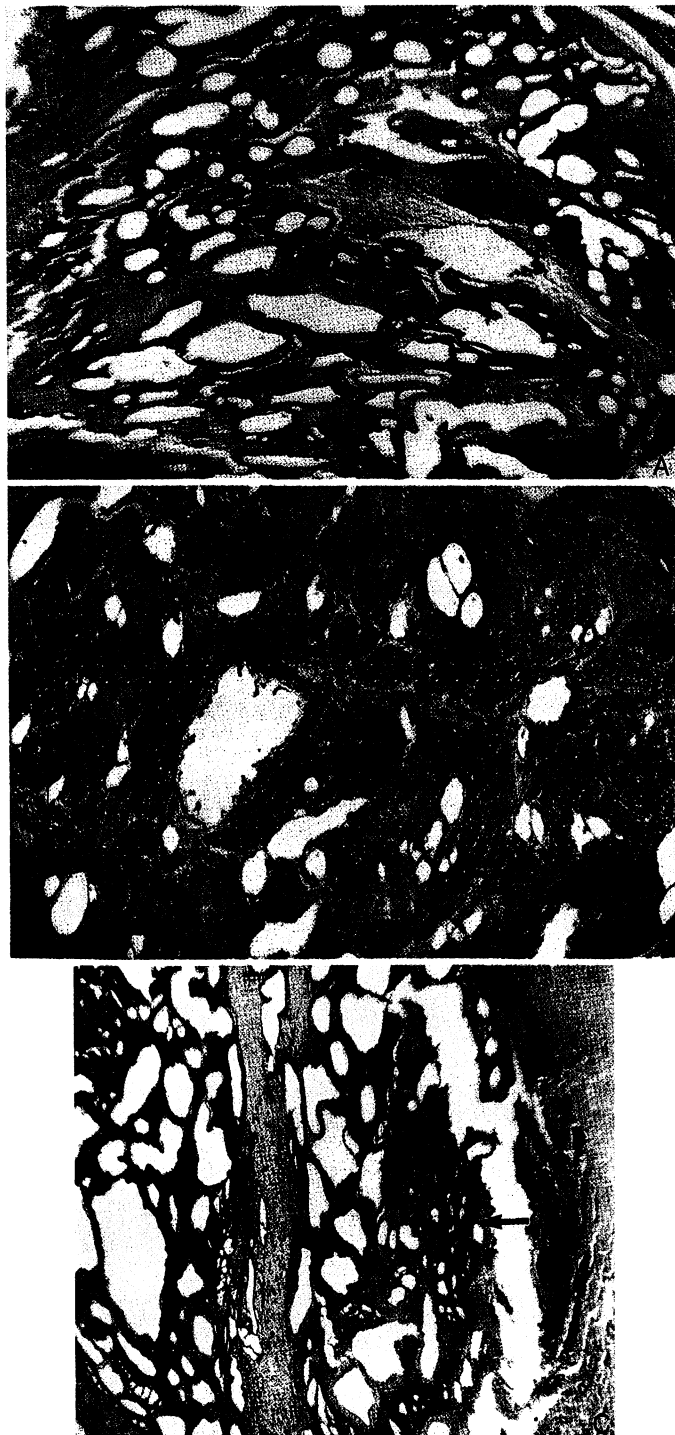

FIG. 3. Cavernous tissue from papaverine group shows: A, significant fibrosis with complete loss of normal architecture (trichrome stain $\times 25$) and B, marked smooth muscle hypertrophy ($\times 85$). C, in section of corpora separated by septum, smooth muscle hypertrophy is demonstrable on one side and fibrosis on other ($\times 20$).

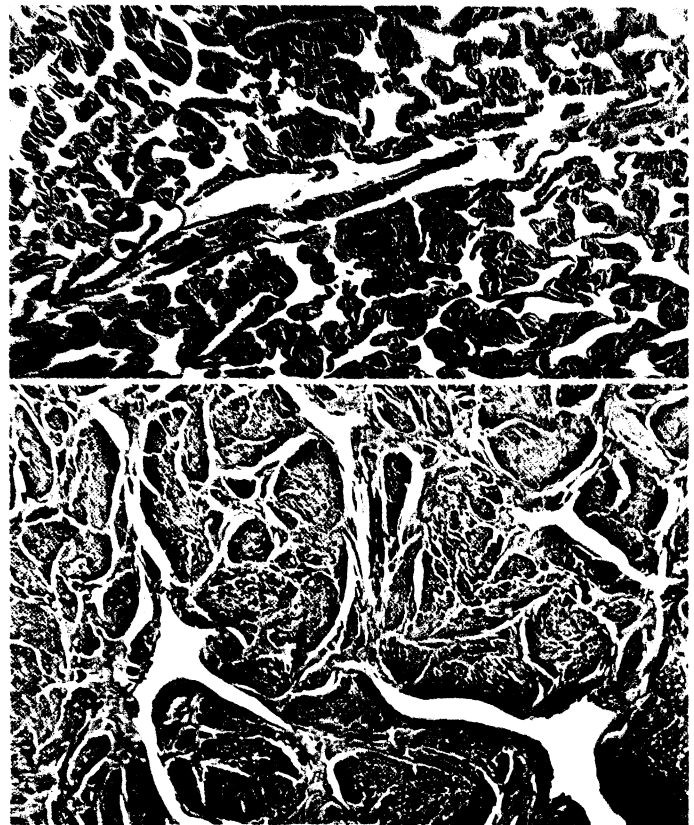

FIG. 4. A, cavernous tissue from PGE_1 group shows only slight degree of smooth muscle hypertrophy with otherwise normal architecture ($\times 16$). B, similar specimen under greater magnification ($\times 85$).

mild to severe fibrosis with an increase in the amount of collagenous tissue, edema, degeneration and atrophy of the smooth muscles (fig. 3A); varying degrees of thickening and hypertrophy of the smooth muscle (fig. 3B). Interestingly, in the segments where both corpora are separated by the septum, there was more pronounced fibrosis with fragmentation and atrophy of the smooth muscles on the injected side, whereas the other side showed prominent smooth-muscle hypertrophy with a relative decrease in the amount of intervening loose areolar tissue and consequently a relative decrease in the size of the sinusoidal spaces (fig. 3C).

Few pathologic changes were found in the PGE_1 group (fig. 4A). Similar to the findings in the saline group, a very localized area of increased collagen and a decrease in smooth muscle mass were seen in a few sections from the middle segment. In addition, a slight degree of smooth-muscle hypertrophy, less than that seen in the papaverine group, was consistently seen in the proximal and distal segments in all three monkeys (fig. 4B).

Transmission electron microscopy (TEM). This confirmed the findings seen under light microscopy. Specimens from the two control monkeys and from the saline group showed smooth muscle bundles with loose areolar tissue, nerve bundles and arterioles in the trabeculae (fig. 5). In the PGE_1 group, the normal architecture was preserved; however, the smooth muscles showed a slight degree of hypertrophy compared with the control animals and the saline group (fig. 6). In the papaverine group, TEM showed complete distortion of the normal histologic findings. In some areas, the smooth muscles showed a severe degree of hypertrophy with infolding of the plasma membrane and a marked reduction in the amount of intervening loose areolar tissue (fig. 7A). In other areas, especially on the injected side, atrophy and degeneration of the smooth muscles with replacement of the whole area by collagenous tissue were the dominating feature (fig. 7B).

DISCUSSION

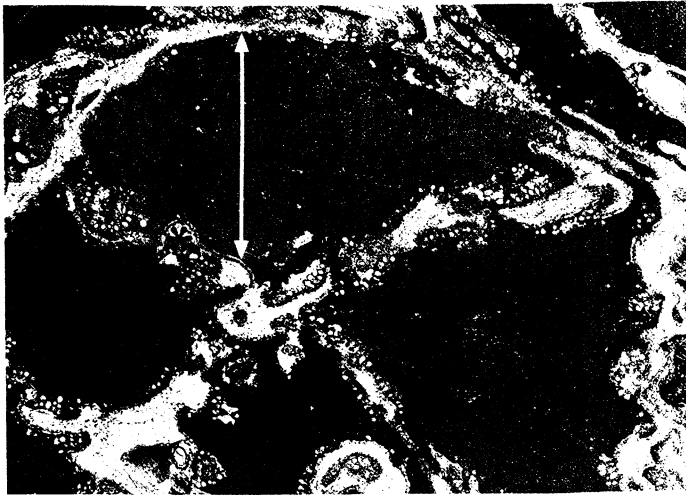

FIG. 5. Transmission electron microscopy of control specimen shows bundles of smooth muscles with intervening connective tissue (*) ($\times 9000$). Compare with hypertrophied smooth muscle in fig. 7A.

FIG. 6. TEM from PGE₁ group shows slight increase in size of smooth muscles with relative decrease in connective tissue trabeculae (*) ($\times 9000$).

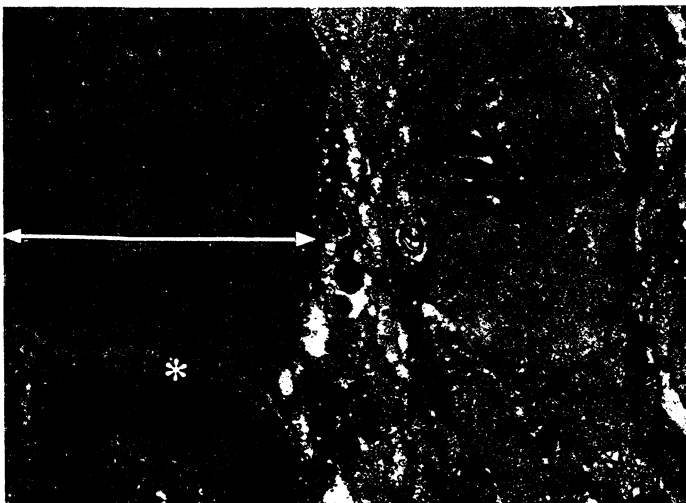

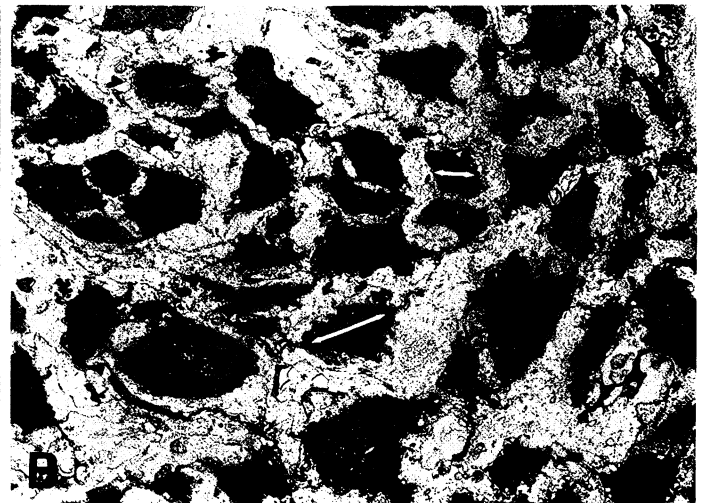

FIG. 7. TEM from papaverine group shows: A, marked increase in size of smooth muscles (compare with fig. 5) ($\times 9000$), and B, atrophy and degeneration of smooth muscles ($\times 3000$).

Pharmacologic treatment of impotence has gained widespread acceptance. Indeed, the use of the intracavernous injection technique has increased rapidly, although the ideal agent has yet to be identified. We believe that the ideal drug for intracavernous injection is that which results in a good erectile response of reasonable duration and which can be used repeatedly with minimal local or systemic side-effects or none.

For a vasoactive agent to be effective in producing erection, it should increase arterial flow, sinusoidal relaxation, and venous resistance.²⁰⁻²³ Papaverine, a potent smooth-muscle relaxant whose effect derives from either inhibition of cyclic adenosine monophosphate/phosphodiesterase²⁴ or an antinicotinic action,²⁵ has been shown to do so in animal^{26,27} and human studies.^{10,11}

Similarly, PGE₁, which has been reported to diminish the output of norepinephrine,²⁸ consequently blocks the adrenergic tone in cavernous smooth muscle. Stackl et al.²⁹ have also shown that PGE₁ increases arterial blood flow in the cavernous artery in humans. In addition, human clinical trials of intracavernous injection of PGE₁ have shown its effectiveness, even in patients who don't respond to other agents, with no systemic or local side effects.^{12,17,18} The action of PGE₁ on norepinephrine output might be of value, especially in patients with psychogenic impotence.

It appears from both animal and clinical studies that both papaverine and PGE₁ are capable of producing erection by bypassing the neurogenic influence through those two different mechanisms.

In our study, papaverine resulted initially in full erection, whereas PGE₁ caused only tumescence. We believe that this is probably due to the fact that papaverine exerts its action nonspecifically on the cavernous tissue, whereas PGE₁ interacts with specific receptors on the effector cells, which vary in number with different species.³⁰ Roy et al.³¹ and Saenz de Tejada et al.³² have reported that human cavernous tissue can generate prostaglandins *in vitro*. We are currently performing more studies to document and quantify the number of PGE₁ receptors in the corpora cavernosa of both men and primates.

Despite the initial effectiveness of both drugs, the pattern of erectile response varied considerably with repeated injections. The PGE₁ group maintained their erectile response with essential consistency and without any complications or clinical evidence of fibrosis. In contrast, the papaverine group showed some loss of erectile capability over time, evidenced by marked

shortening in the duration of erection (two monkeys) and complete loss of response (one monkey). The gradual decrease of the erectile response was explained by the histologic findings, which showed marked degeneration and atrophy of the smooth muscles and their replacement by collagen fibers, resulting in a change in the compliance of the sinusoidal system.

In addition to the clinical evidence of local induration and fibrosis of the penis in the papaverine group, two monkeys showed a significant elevation of liver enzymes without any pathologic changes in hepatic architecture. We are not sure whether this represents a systemic side effect of chronic papaverine use or resulted from the ketamine anesthesia. However, the absence of elevated liver enzymes in the other animals and the previous reports of papaverine-induced chronic liver disease³³⁻³⁵ make the first possibility more likely. We feel that this systemic side effect requires further investigation and warrants caution.

Similar to the discrepancy in the erectile response, results of histologic examination of the cavernous tissue varied markedly among the three groups and revealed interesting information. The consistent finding of a localized area of mild fibrosis at the site of repeated needle puncture would signify that intracavernous injection therapy is traumatic, regardless of the agent used. Recent reports of an implantable intracavernous drug delivery system³⁶ as well as with the transcutaneous route³⁷ may offer an alternative. Both PGE₁ and papaverine showed smooth-muscle hypertrophy, which was more pronounced in the latter group. This makes us believe that repeated injection of any vasoactive agent will cause smooth-muscle hypertrophy whose degree is probably relative to the drug's duration of action. The fact that PGE₁ is metabolized locally within the cavernous tissue³⁸ may explain the absence of prolonged erections commonly seen with papaverine injections³⁹ and the consequently lesser degree of smooth-muscle hypertrophy.

In addition to the marked degree of smooth-muscle hypertrophy and loss of connective tissue trabeculae in the papaverine group, there was severe fibrosis, degeneration and atrophy of the smooth muscles with a complete loss of normal architecture. These findings agree with previous studies in animals¹³ and with clinical observations in humans,^{7,40} where fibrosis and angulation of the tunica albuginea have been reported after repeated injection. One can hypothesize from the absence of severe fibrosis in the other two groups that the local irritation of the cavernous tissue from papaverine may result from its high acidity.⁴¹ The facts that the pH of PGE₁ is similar to that of saline (5.0) and that it is an endogenous substance that is locally metabolized make it less irritating to the cavernous tissue.

From our study, one can conclude the following: Intracavernous injection of both papaverine and prostaglandin E₁ produces a good erectile response; however, the decrease in response and the marked histologic changes and complete loss of normal architecture over time with chronic papaverine use make PGE₁ the more appropriate agent. In addition, the ability of PGE₁ to diminish the output of norepinephrine may render it more efficient in the differential diagnosis of psychogenic impotence.

The intracavernous injection technique is an excellent mode of therapy in patients with erectile dysfunction. However, it is not absolutely safe, as the unavoidable trauma from repeated needle puncture results in an area of fibrosis at the site of injection, regardless of the agent used. In addition, repeated injection of any vasoactive agent may result in some degree of smooth-muscle hypertrophy.

REFERENCES

1. Virag, R.: Intracavernous injection of papaverine for erectile failure. *Lancet*, **2**: 938, 1982.
2. Brindley, G. S.: Cavernosal alpha-blockade: a new technique for investigating and treating erectile impotence. *Br. J. Psychiatry*, **143**: 332, 1983.
3. Willis, E., Ottesen, B., Wagner, G., Sundler, F. and Fahrenkrug, J.: Vasoactive intestinal polypeptide (VIP) as a possible neurotransmitter involved in penile erection. *Acta Physiol. Scand.*, **113**: 545, 1981.
4. Ottesen, B., Wagner, G., Virag, R. and Fahrenkrug, J.: Penile erection: Possible role for vasoactive intestinal polypeptide as a neurotransmitter. *Br. Med. J.*, **288**: 9, 1984.
5. Juenemann, K. P., Lue, T. F., Jadallah, S. A., Nunes, L. and Tanagho, E. A.: The role of vasoactive intestinal polypeptide (VIP) as a neurotransmitter in canine erection: A combined in vivo and immunohistochemical study. *J. Urol.*, **138**: 871, 1987.
6. Roy, J. B., Petrone, R., Said, S. I. and Paul, S.: Clinical trial of intracavernous vasoactive intestinal peptide to induce penile erection. *J. Urol.*, **139**: 251A, 1988.
7. Zorognotti, A. W. and Lefleur, R. S.: Auto-injection of the corpus cavernosum with a vasoactive drug combination for vasculogenic impotence. *J. Urol.*, **133**: 39, 1985.
8. Stief, C., Baehren, W., Beckert, R. and Altwein, J. E.: Corpus cavernosum autoinjection therapy (CAT) at home for erectile dysfunction. *J. Urol.*, **135**: 362A, 1986.
9. Virag, R., Frydman, D., Legman, M., Virag, H.: Intracavernous injection of papaverine as a diagnostic and therapeutic method in erectile failure. *Angiology*, **35**: 79, 1984.
10. Lue, T. F., Hricak, H., Marich, K. W. and Tanagho, E. A.: Vasculogenic impotence evaluated by high-resolution ultrasonography and pulsed Doppler spectrum analysis. *Radiology*, **155**: 777, 1985.
11. Lue, T. F., Hricak, H., Schmidt, R. A. and Tanagho, E. A.: Functional evaluation of penile veins by cavernosography in papaverine-induced erection. *J. Urol.*, **135**: 679, 1986.
12. Sidi, A. A., Cameron, J. S., Duffy, L. M., and Lange, P. H.: Intracavernous drug-induced erections in the management of male erectile dysfunction: Experience with 100 patients. *J. Urol.*, **135**: 704, 1986.
13. Abozeid, M., Juenemann, K. P., Luo, J.-A., Lue, T. F., Yen, T. S. B. and Tanagho, E. A.: Chronic papaverine treatment: The effect of repeated injections on the simian erectile response and penile tissue. *J. Urol.*, **138**: 1263, 1987.
14. Hashmat, A. I. and Abraham, J.: Papaverine-induced priapism. A lethal complication. *J. Urol.*, **137**: 201A, 1987.
15. Templeton, A. A., Cooper, I. and Kelly, R. W.: Prostaglandin concentrations in the semen of fertile men. *J. Reprod. Fert.*, **52**: 147, 1978.
16. Hedlund, H. and Andersson, K. E.: Contraction and relaxation induced by some prostanoids in isolated human penile erectile tissue and cavernous artery. *J. Urol.*, **134**: 1245, 1985.
17. Porst, H.: Stellenwert von Prostaglandin E₁ (PGE₁) in der Diagnostik der erektilen Dysfunktion (ED) im Vergleich zu Papaverin und Papaverin/Phentolamin bei 61 Patienten mit ED. *Urologe(A)*, **27**: 22, 1988.
18. Stackl, W., Hasun R. and Marberger, M.: Prostaglandin E₁ (PGE₁) The ideal drug for intracavernous autoinjection. *J. Urol.*, **139**: 252A, 1988.
19. Ishii, N., Watanabe, H., Irisawa, C., Kikuchi, Y., Kawamura, S. and Suzuki, K.: Studies on male sexual impotence, report 18. Therapeutic trial with prostaglandin E₁ for organic impotence. *Nippon Hsiyokika, Gakkai Zashi*, **77**: 954, 1988. (English abstract)
20. Newman, H. F. and Northup, J. D.: Mechanism of human penile erection: An overview. *Urology*, **17**: 399, 1981.
21. Michal, V., Simana, J., Rehak, J. and Masin, J.: Haemodynamics of erection in man. *Physiologia Bohemoslovaca*, **32**: 497, 1983.
22. Wagner, G.: Erection: Physiology and endocrinology. In Wagner, G., Green R. (eds): *Impotence: Physiological, Psychological, Surgical Diagnosis and Treatment*. New York: Plenum Press, p. 25, 1981.
23. Shirai, M., Ishii, N., Mitsukawa, S., Matsuda, S. and Nakamura, M.: Hemodynamic mechanism of erection in the human penis. *Arch. Androl.*, **1**: 345, 1978.
24. Poch, G. and Kukovetz, W. R.: Papaverine-induced inhibition of phosphodiesterase activity in various mammalian tissues. *Life Sci.*, **10**(Part 1): 133, 1971.
25. Bauer, V. and Capek, R.: Studies on the neuropharmacology of papaverine-III: The inhibition of ganglionic transmission. *Neuropharmacology*, **11**: 697, 1972.

26. Fournier, G. R. Jr., Juenemann, K.-P., Lue, T. F. and Tanagho, E. A.: Mechanisms of venous occlusion during canine penile erection: An anatomic demonstration. *J. Urol.*, **137**: 163, 1987.
27. Juenemann, K.-P., Lue, T. F., Fournier, G. R., Jr. and Tanagho, E. A.: Hemodynamics of papaverine- and phentolamine-induced penile erection. *J. Urol.*, **136**: 158, 1986.
28. Hedquist, P.: PG and prostaglandin synthesis inhibitors of norepinephrine release from vascular tissue. In Robinson H. J., Vane, E. R. (eds): *Prostaglandin Synthetase Inhibitors*. New York. Raven Press p. 303, 1973.
29. Stackl, W., Hasun, R. and Marberger, M.: Intracavernous injection of prostaglandin E₁ in impotent men. *J. Urol.*, **140**: 66, 1988.
30. Limas, C. and Limas, C.: Prostaglandin receptors in rat kidney. *Arch. Biochem. Biophys.*, **223**: 32, 1984.
31. Roy, A. C., Tan, S. M., Kottegoda, S. R. and Ratnam, S.: Ability of human corpora cavernosa muscle to generate prostaglandins and thromboxanes in vitro. *IRCS Med. Sci.*, **12**: 608, 1984.
32. Saenz de Tejada, I., Carson, M. P., Taylor, L., Polgar, P. and Goldstein, I.: Prostaglandin production by human corpus cavernosum endothelial cells (HCC EC) in culture. *J. Urol.*, **139**: 252A, 1988.
33. Poncin, E., Silvain, C., Touchard, G., Barbier, J. and Beauchant, M.: Papaverine-induced chronic liver disease. *Gastroenterology*, **90**: 1951, 1986.
34. Kiaer, H. W., Olsen, S. and Ronnov-Jessen, V.: Hepatotoxicity of papaverine: Histologic lesions. *Arch. Pathol.*, **98**: 292, 1974.
35. Pathy, M. S. and Reynolds, A. J.: Papaverine and hepatotoxicity. *Postgrad. Med. J.*, **56**: 488, 1980.
36. Stief, C. G., Wetterauer, U., Popken, G. and Sommerkamp, H.: Experience with an intracavernous drug delivery system. *J. Urol.*, **139**: 328A, 1988.
37. Owen, J., Condra, M., Phillips, P., Surridge, D., Fenemore, J. and Morales, A.: Transcutaneous nitroglycerine enhances the quality of erections in impotent men. Results of a controlled trial. *J. Urol.*, **137**: 201A, 1987.
38. Golub, M., Zia, P. R., Matsuno, M. and Horton, R.: Metabolism of prostaglandins A₁ and E₁ in man. *J. Clin Invest.*, **56**: 1404, 1975.
39. Halsted, D. S., Weigel, J. W., Noble, M. J. and Mebust, W. K.: Papaverine-induced priapism: 2 case reports. *J. Urol.*, **136**: 109, 1986.
40. Lue, T. F. and Tanagho, E. A.: Physiology of erection and pharmacologic management of impotence. *J. Urol.*, **137**: 829, 1987.
41. Samaha, A. M., Jr. and Seidmon, E. J.: Effects of phentolamine on pH of papaverine. *J. Urol.*, **139**: 256A, 1988.